

PATOLOGIA

Ipertrofia Prostatica
Tumore Prostatico
Tumore Vescicale
Tumore Renale
Calcolosi Renale
Tumore del Testicolo

POP

SINTOMI

LUTS
Ematuria
Colica
Scroto Acuto
Nessun Sintomo!



**KEEP
CALM**
IT'S ONLY
AN EXTRA

POP



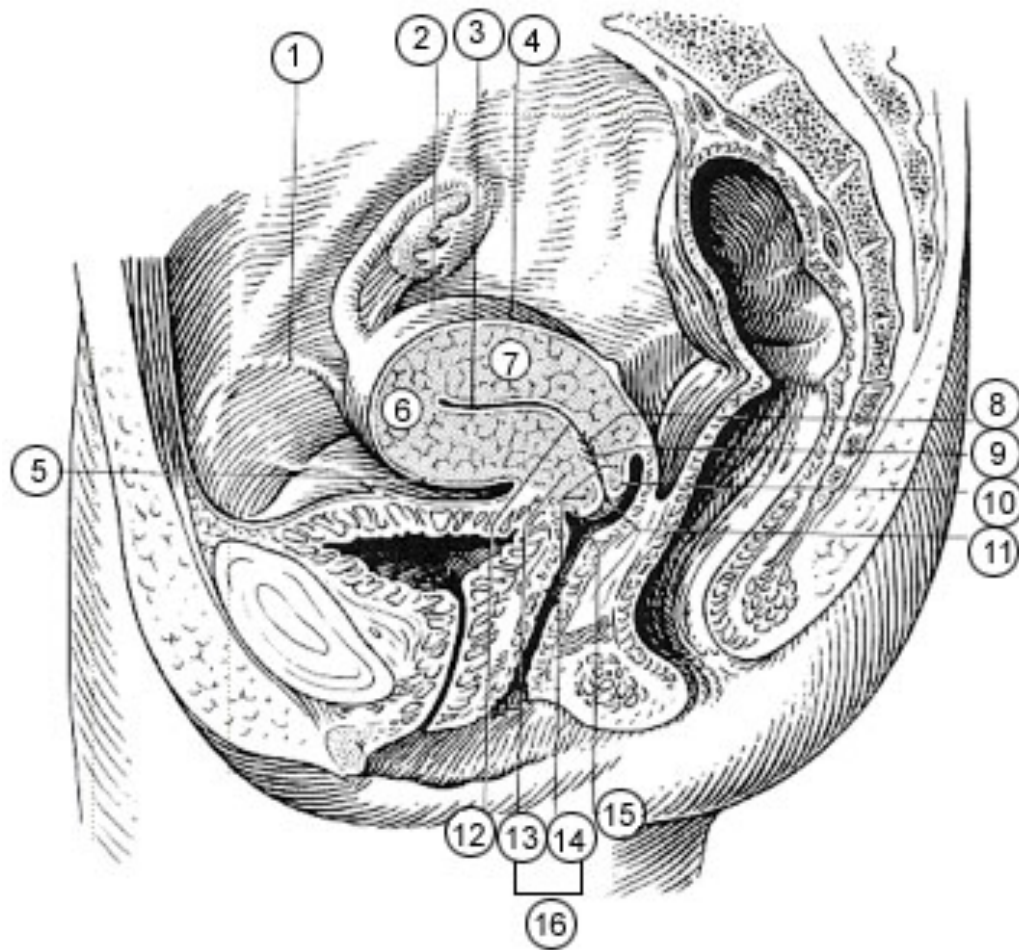

SINTOMI

LUTS
Incontinenza da
Sforzo
Ingombro vag.
Dispareunia



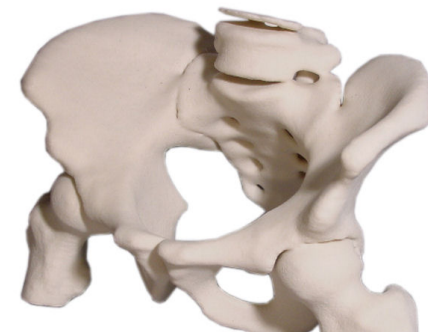

POP

SINTOMI

LUTS
Incontinenza da
Sforzo
Ingombro vag.
Dispareunia



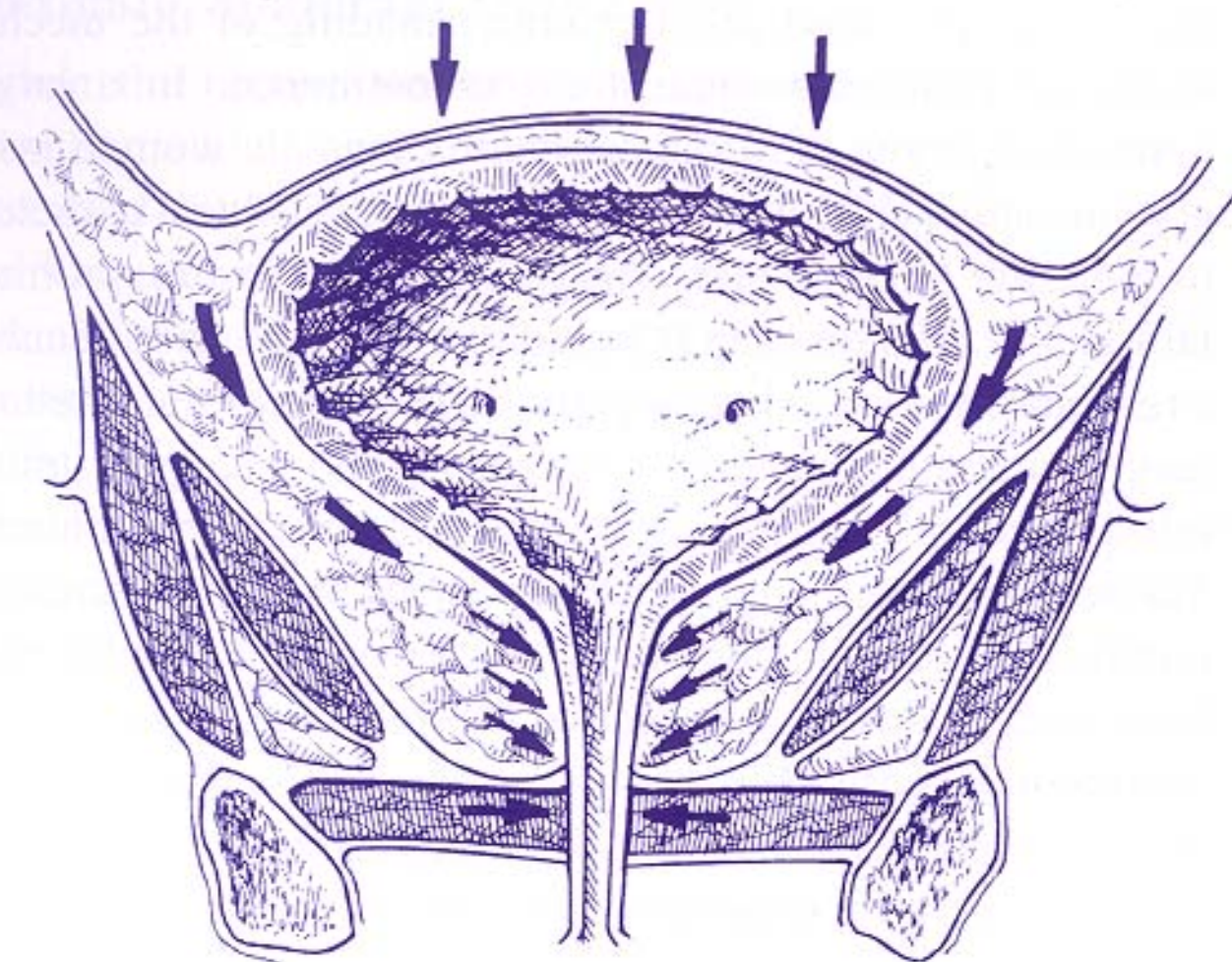

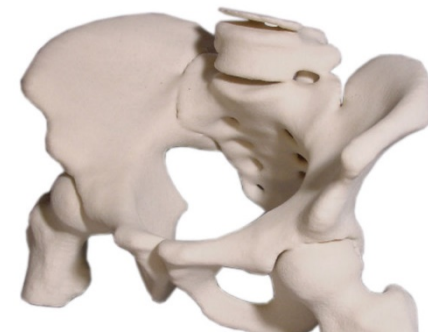

POP



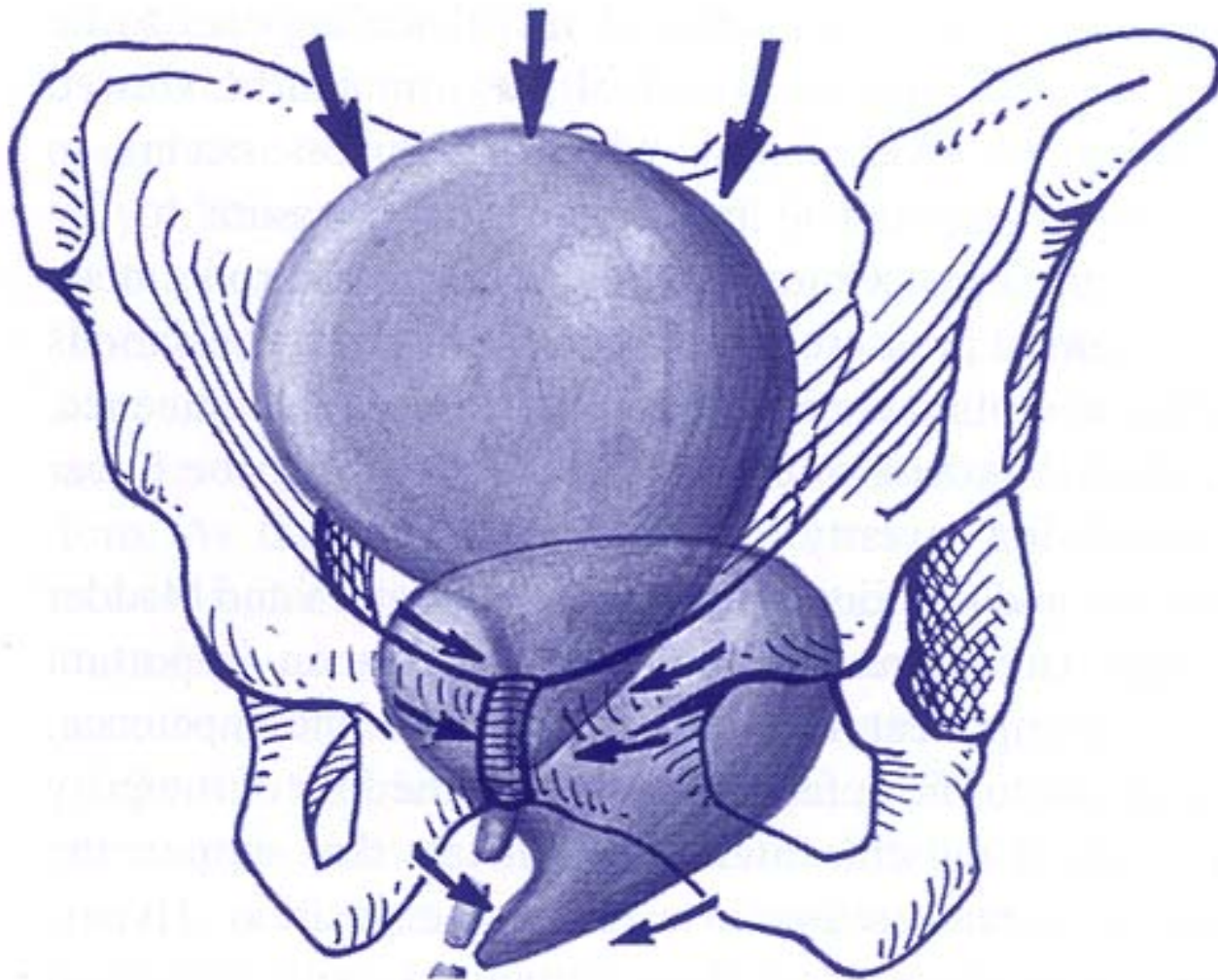

SINTOMI

LUTS

Incontinenza da

Sforzo

Ingombro vag.

Dispareunia



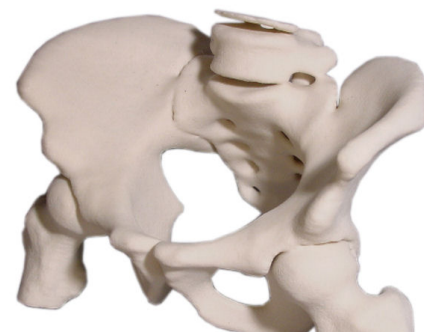

POP

SINTOMI

LUTS
Incontinenza da
Sforzo
Ingombro vag.
Dispareunia



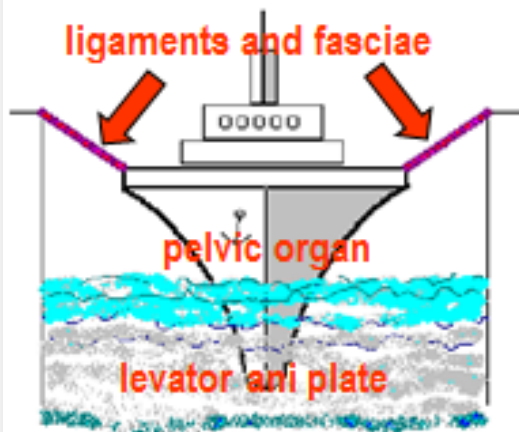

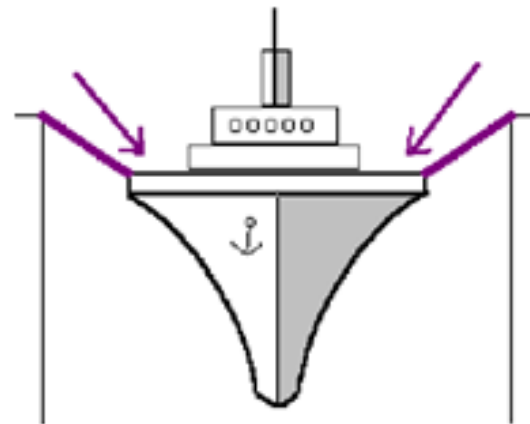

**Interplay
between
muscles/nerves
and
connective tissue**

Incontinenza Urinaria

Qualsiasi perdita di
urina dall'uretra

SINTOMI

LUTS

**Incontinenza da
Sforzo**

Ingombro vag.

Dispareunia

Incontinenza Urinaria

Epidemiologia

SINTOMI

LUTS
Incontinenza da Sforzo
Ingombro vag.
Dispareunia

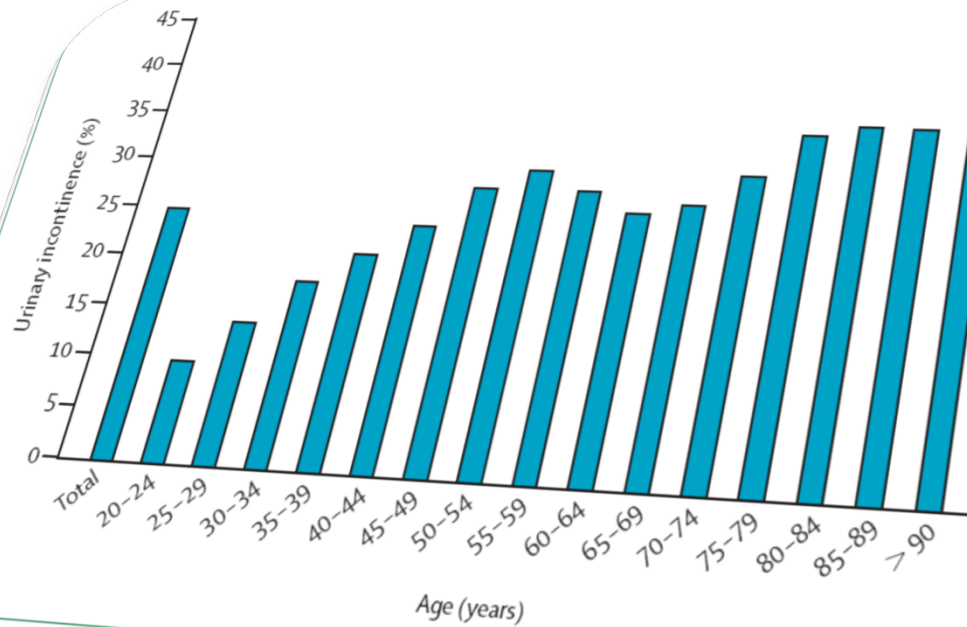

Fig. 2: Prevalence of urinary incontinence in women aged 20 years or more

Incontinenza Urinaria

Epidemiologia

Cumulative incidence of surgery
for Urinary Incontinence and POP



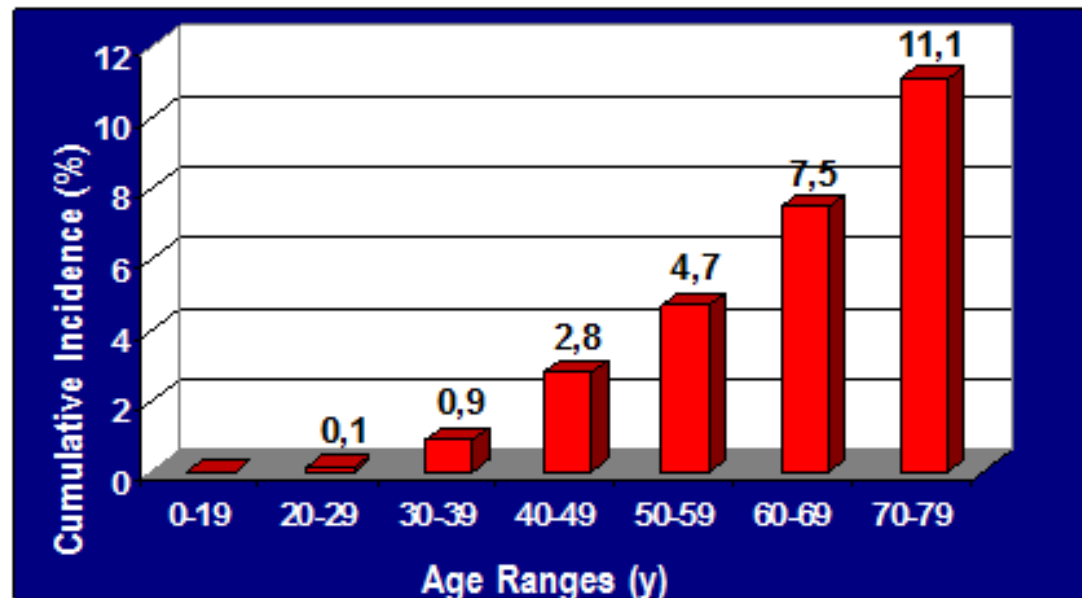

Olsen et al., Obstet Gynecol; 1997

SINTOMI

LUTS

Incontinenza da
Sforzo

Ingombro vag.
Dispareunia

Incontinenza Urinaria

DIAGNOSI



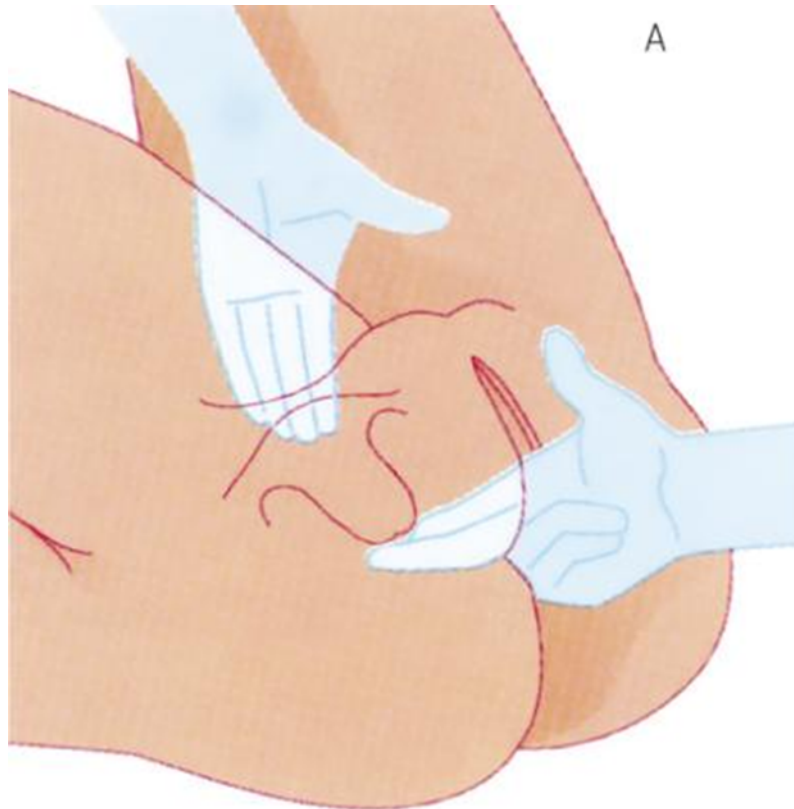

SINTOMI

LUTS

**Incontinenza da
Sforzo**

Ingombro vag.

Dispareunia

Incontinenza Urinaria

DIAGNOSI

Studio Videourodinamico

SINTOMI

LUTS

**Incontinenza da
Sforzo**

**Ingombro vag.
Dispareunia**

visione laterale

POP

SINTOMI

LUTS

**Incontinenza da
Sforzo**

Ingombro vag.

Dispareunia

visione laterale

POP



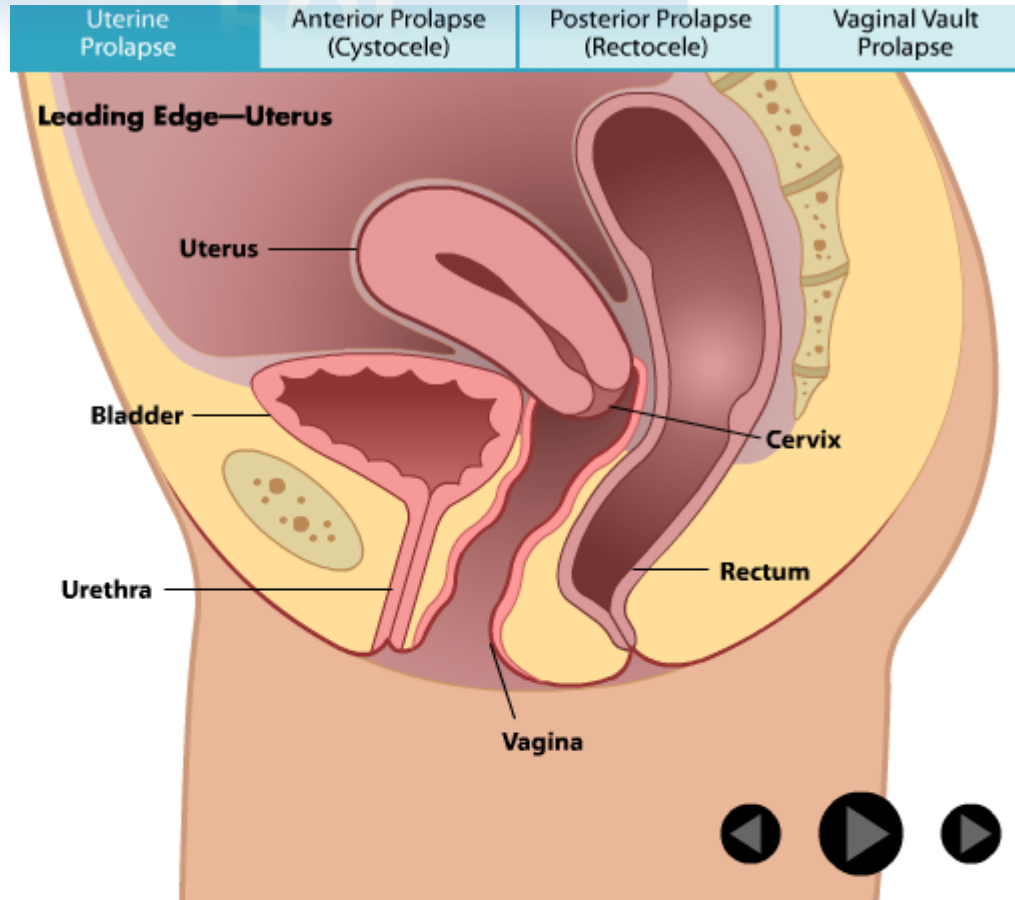

SINTOMI

LUTS
Incontinenza da Sforzo
Ingombro vag.
Dispareunia



visione laterale

POP

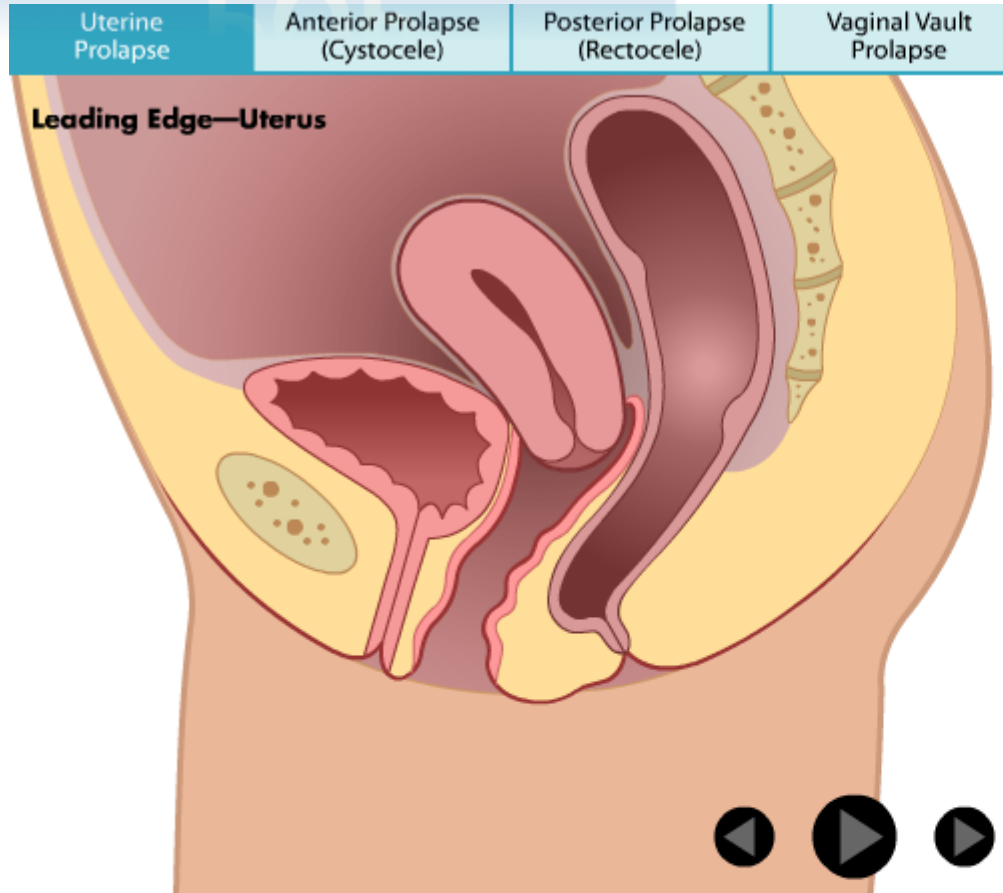

SINTOMI

LUTS
Incontinenza da Sforzo
Ingombro vag.
Dispareunia

visione laterale

POP

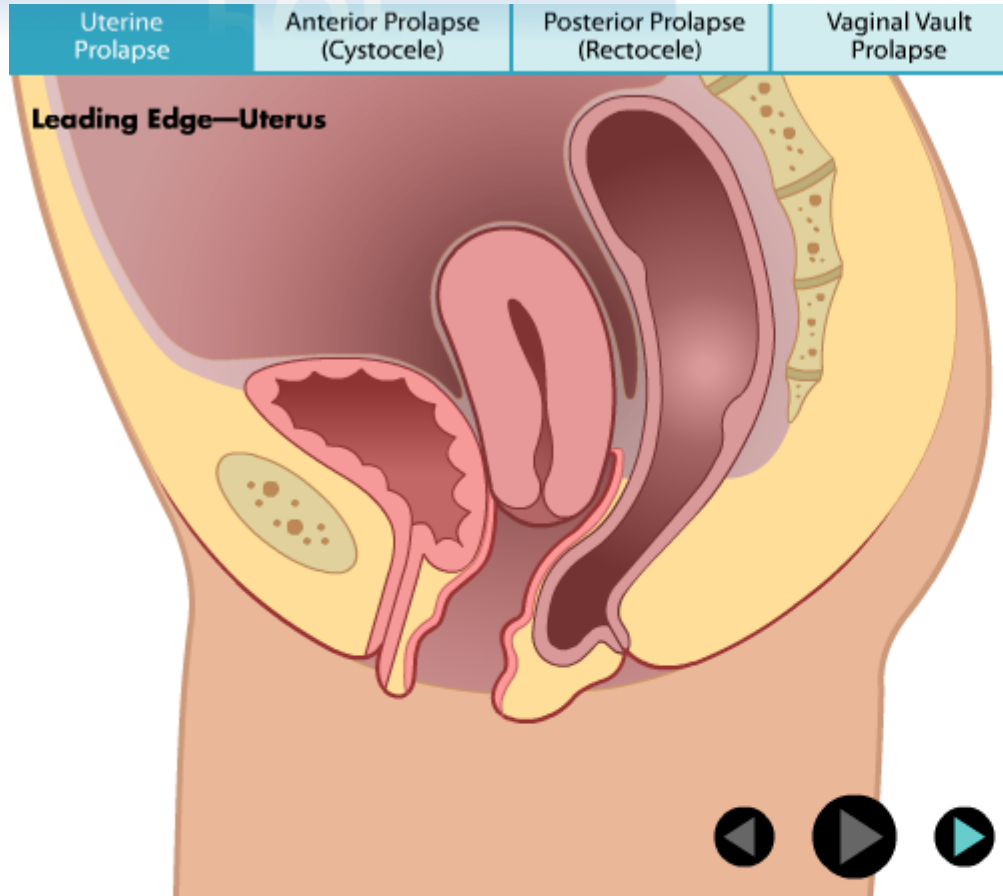

SINTOMI

LUTS
Incontinenza da Sforzo
Ingombro vag.
Dispareunia

visione laterale

POP



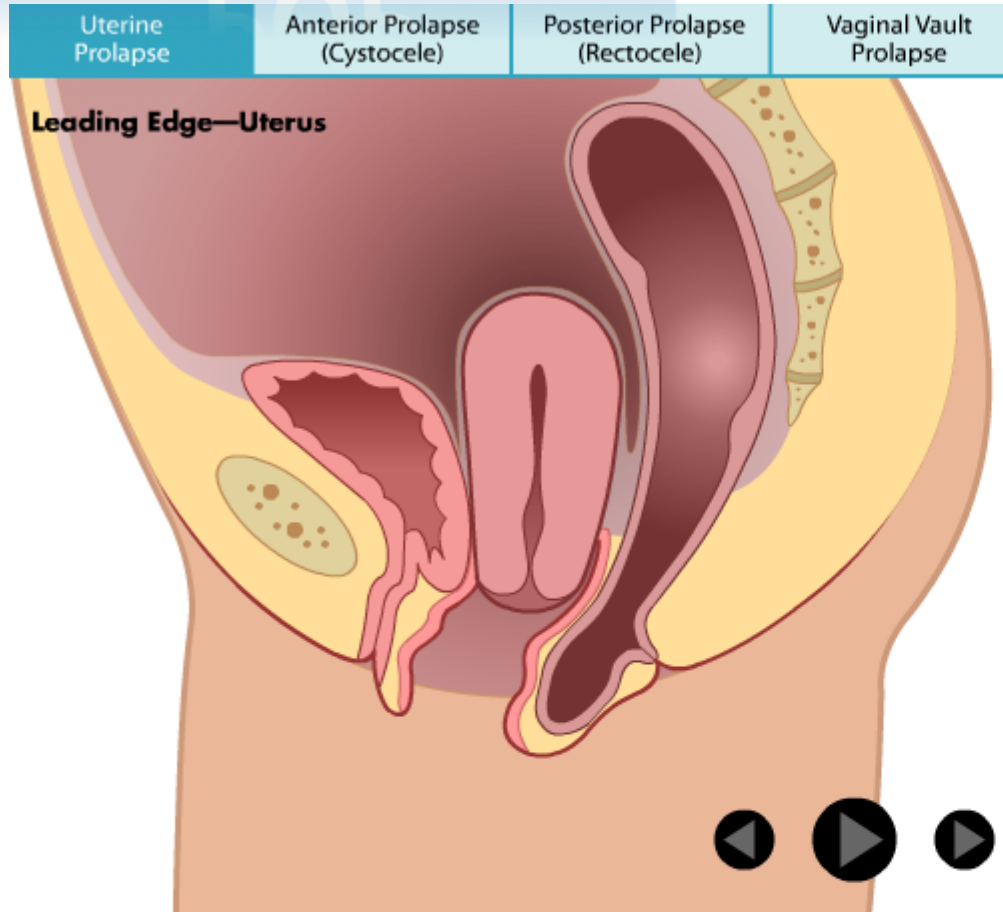

SINTOMI

LUTS
Incontinenza da Sforzo
Ingombro vag.
Dispareunia

visione laterale

POP

SINTOMI

Uterine Prolapse

Anterior Prolapse (Cystocele)

Posterior Prolapse (Rectocele)

Vaginal Vault Prolapse

Leading Edge—Uterus

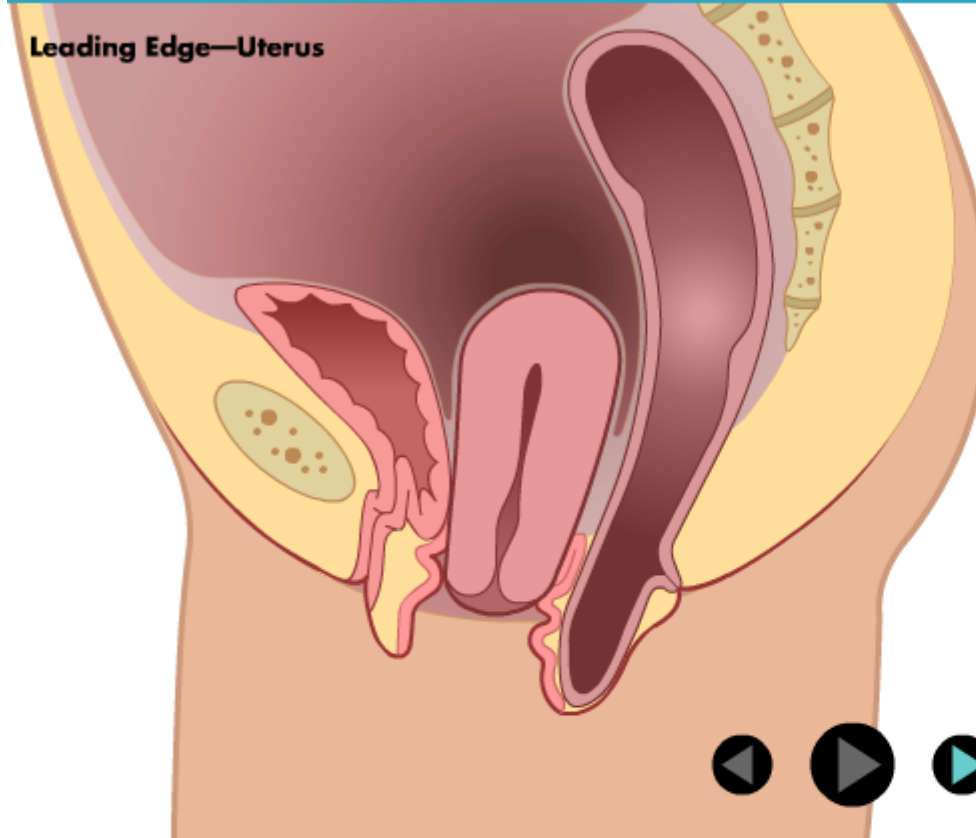

LUTS

Incontinenza da
Sforzo
Ingombro vag.
Dispareunia

visione laterale

POP



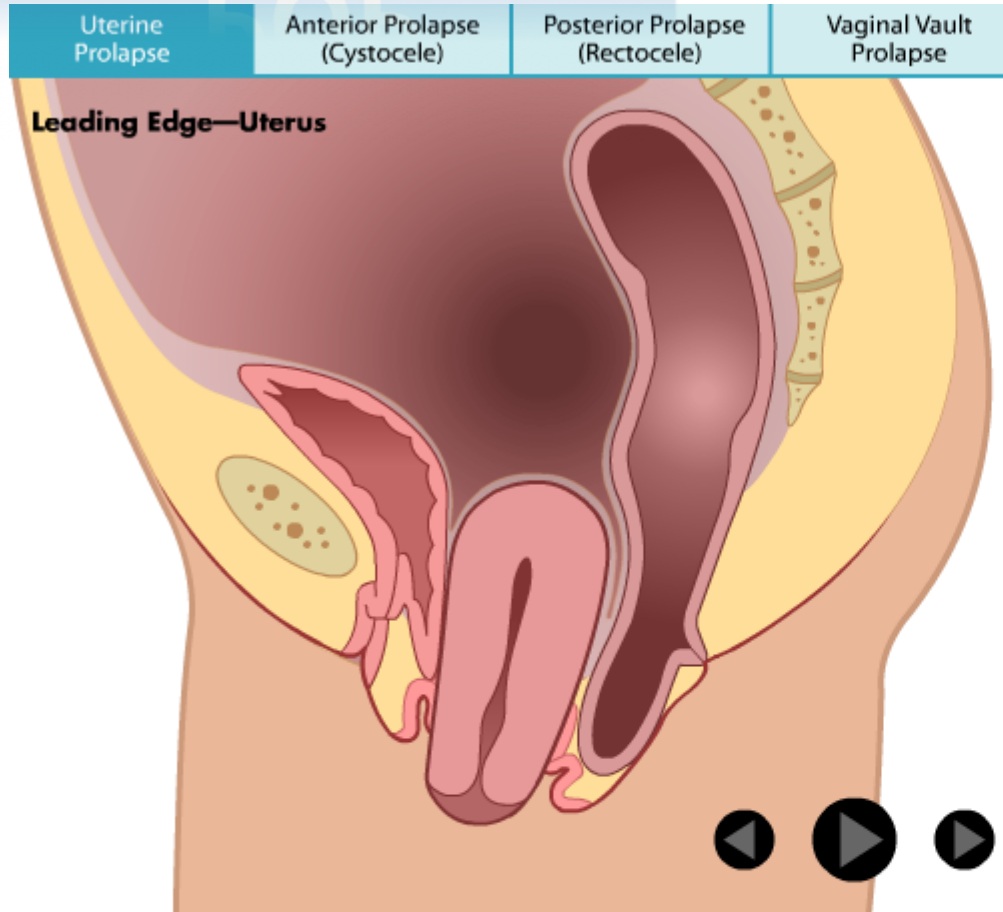

SINTOMI

LUTS
Incontinenza da Sforzo
Ingombro vag.
Dispareunia

visione laterale

POP

Uterine Prolapse	Anterior Prolapse (Cystocele)	Posterior Prolapse (Rectocele)	Vaginal Vault Prolapse
------------------	-------------------------------	--------------------------------	------------------------

Leading Edge—Uterus



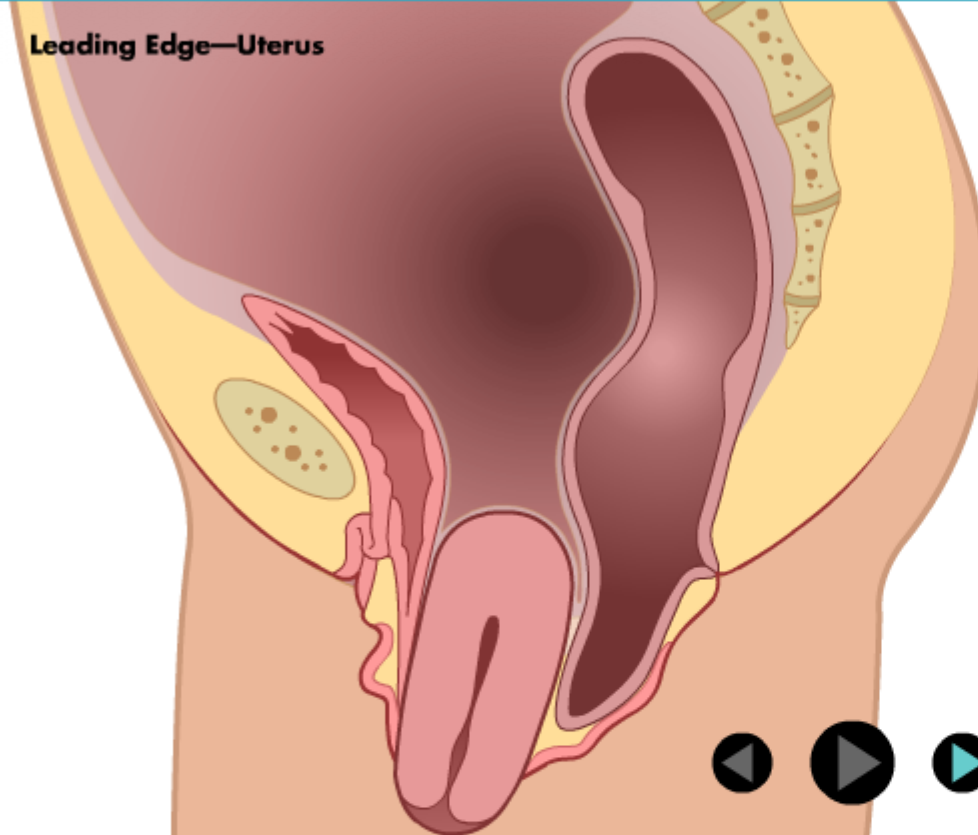

SINTOMI

LUTS

Incontinenza da
Sforzo
Ingombro vag.
Dispareunia

visione laterale

POP

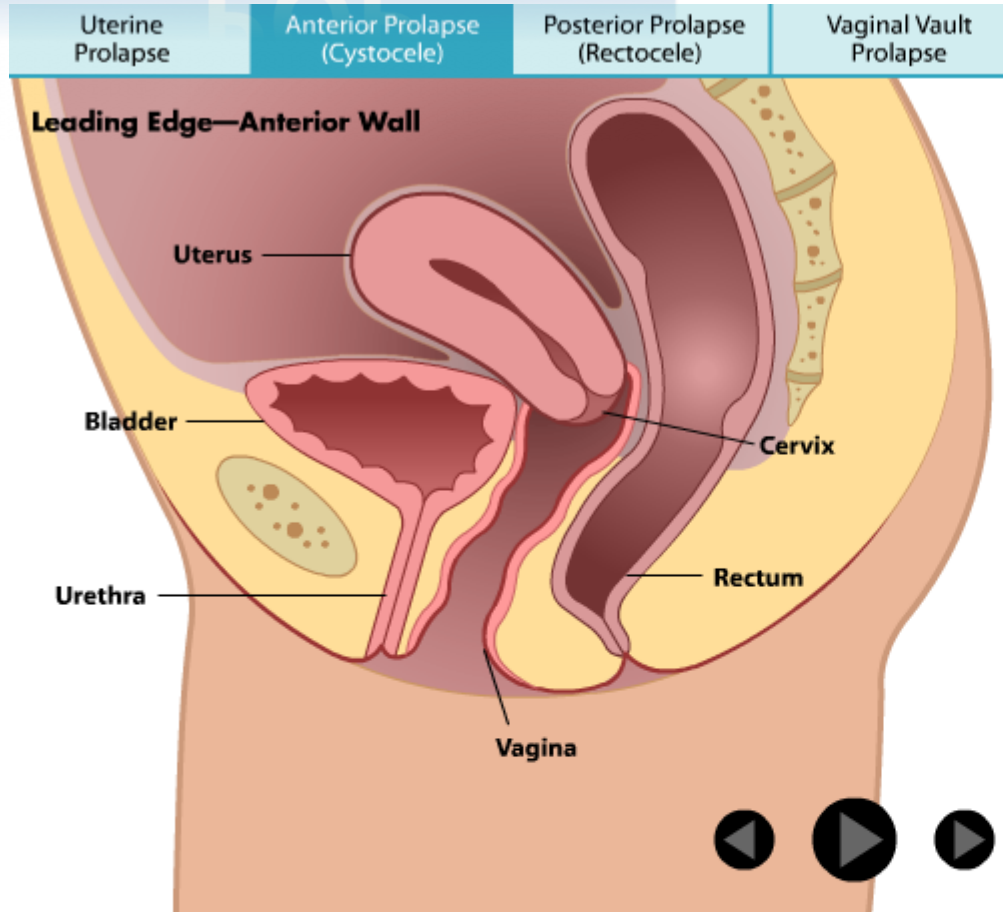

SINTOMI

LUTS
Incontinenza da Sforzo
Ingombro vag.
Dispareunia

visione laterale

POP

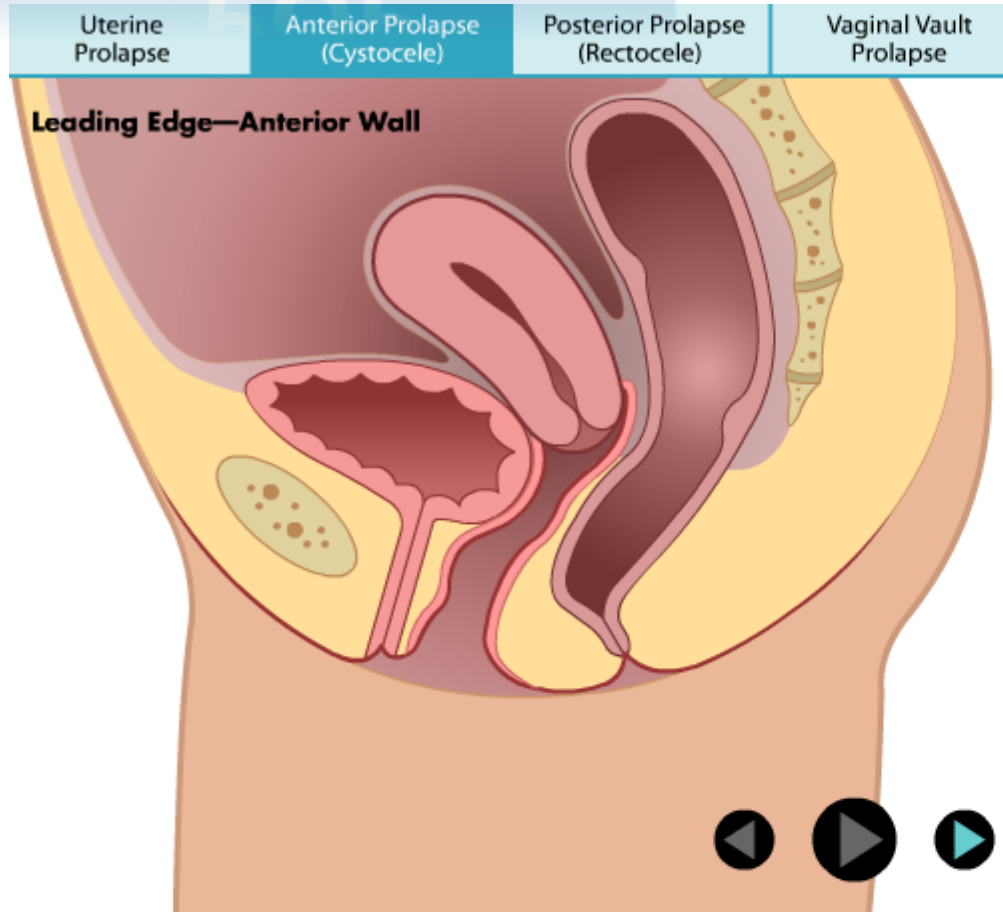

SINTOMI

LUTS
Incontinenza da Sforzo
Ingombro vag.
Dispareunia

visione laterale

POP



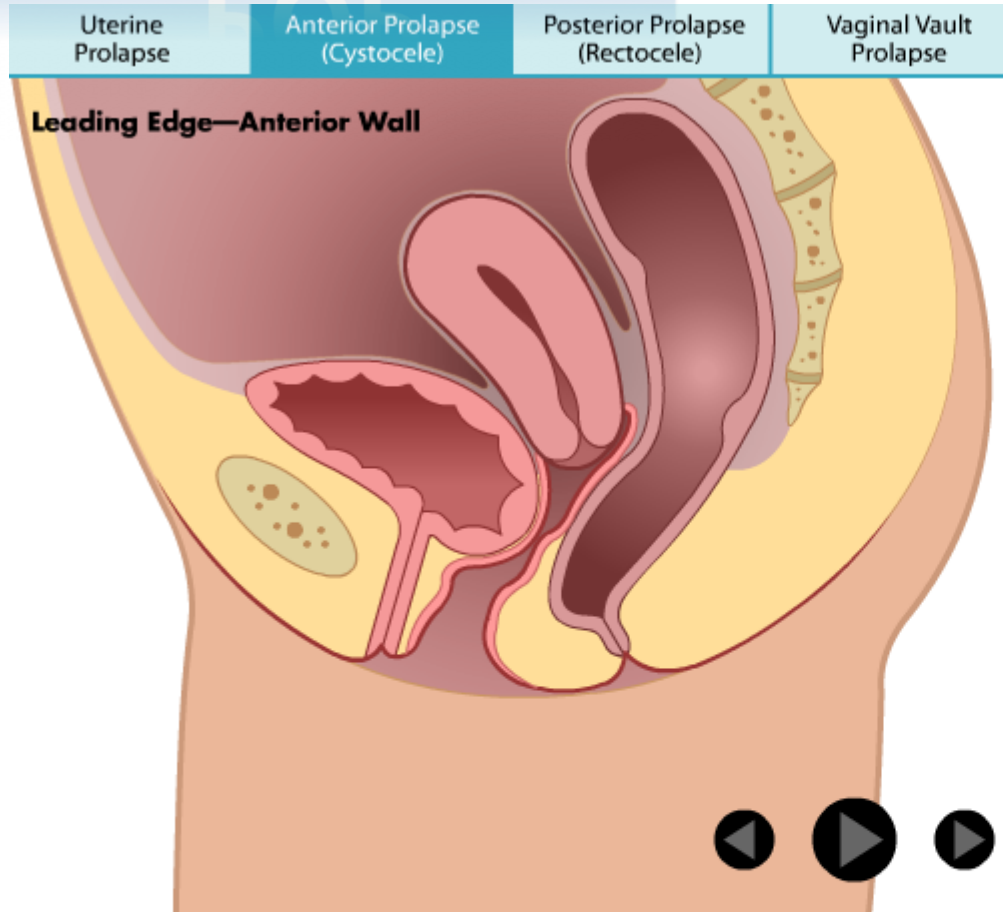

SINTOMI

LUTS

Incontinenza da
Sforzo
Ingombro vag.
Dispareunia

visione laterale

POP

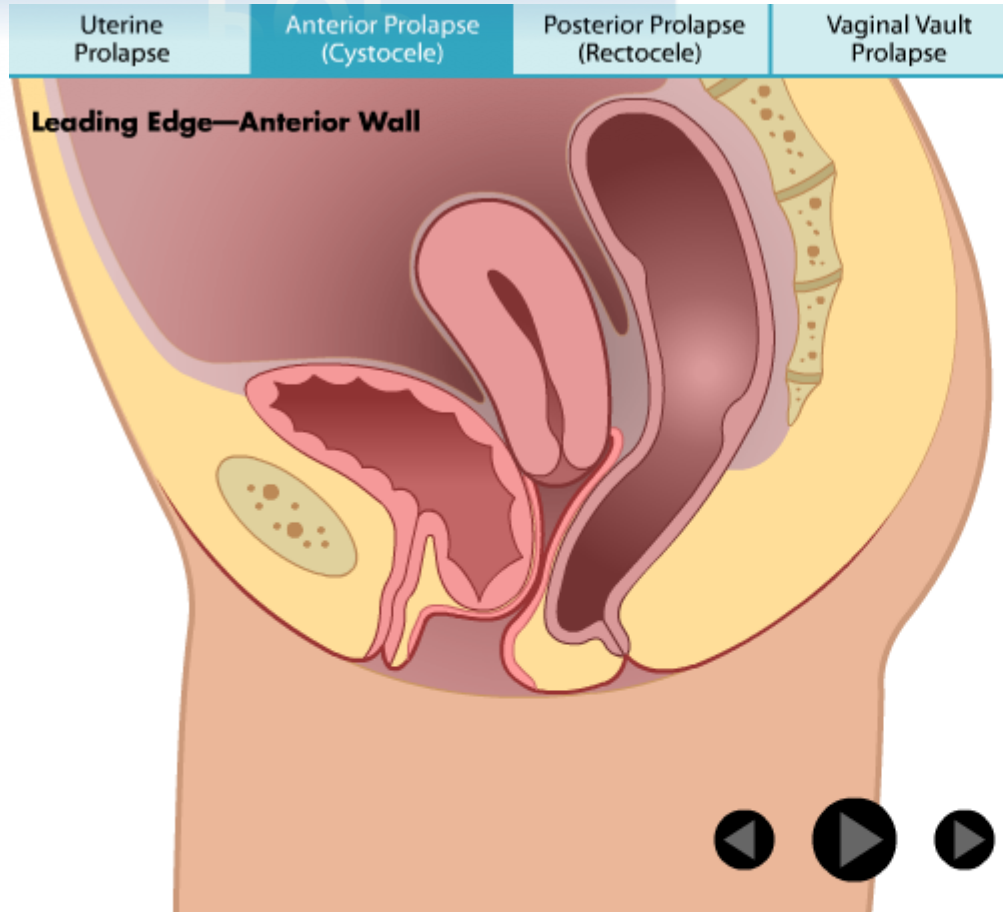

SINTOMI

LUTS
Incontinenza da Sforzo
Ingombro vag.
Dispareunia

visione laterale

POP



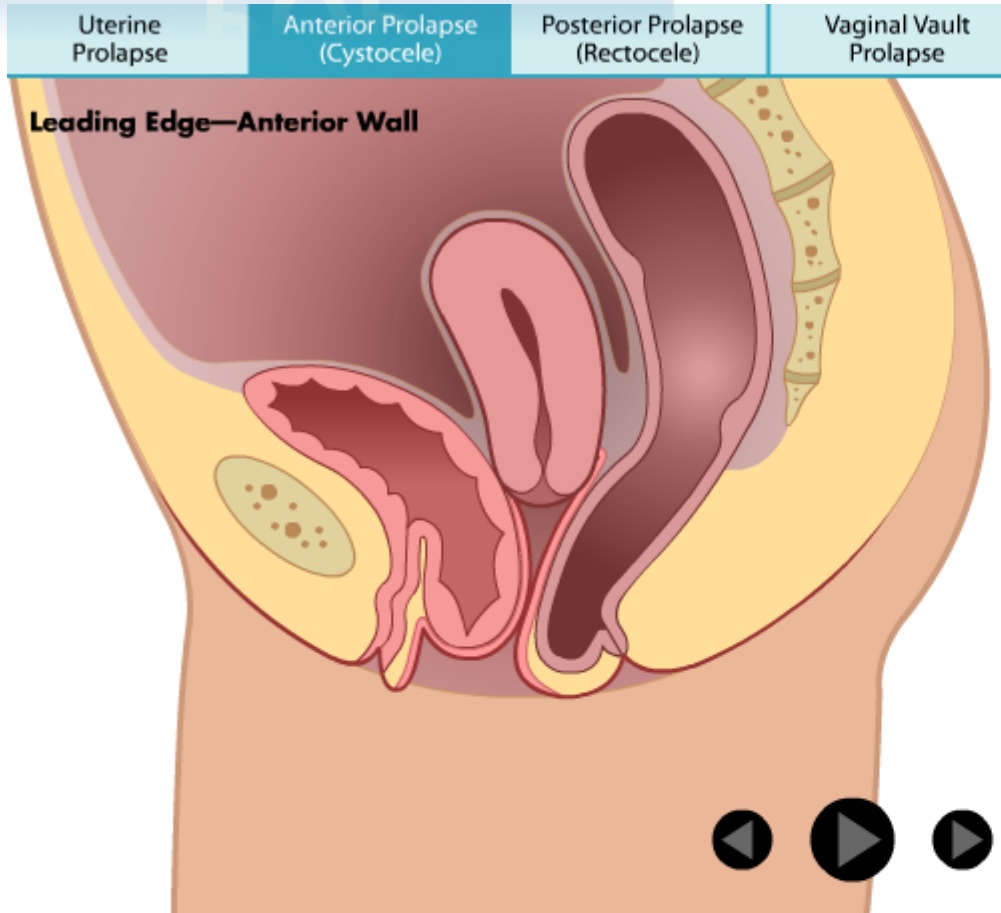

SINTOMI

LUTS

Incontinenza da
Sforzo
Ingombro vag.
Dispareunia

visione laterale

POP

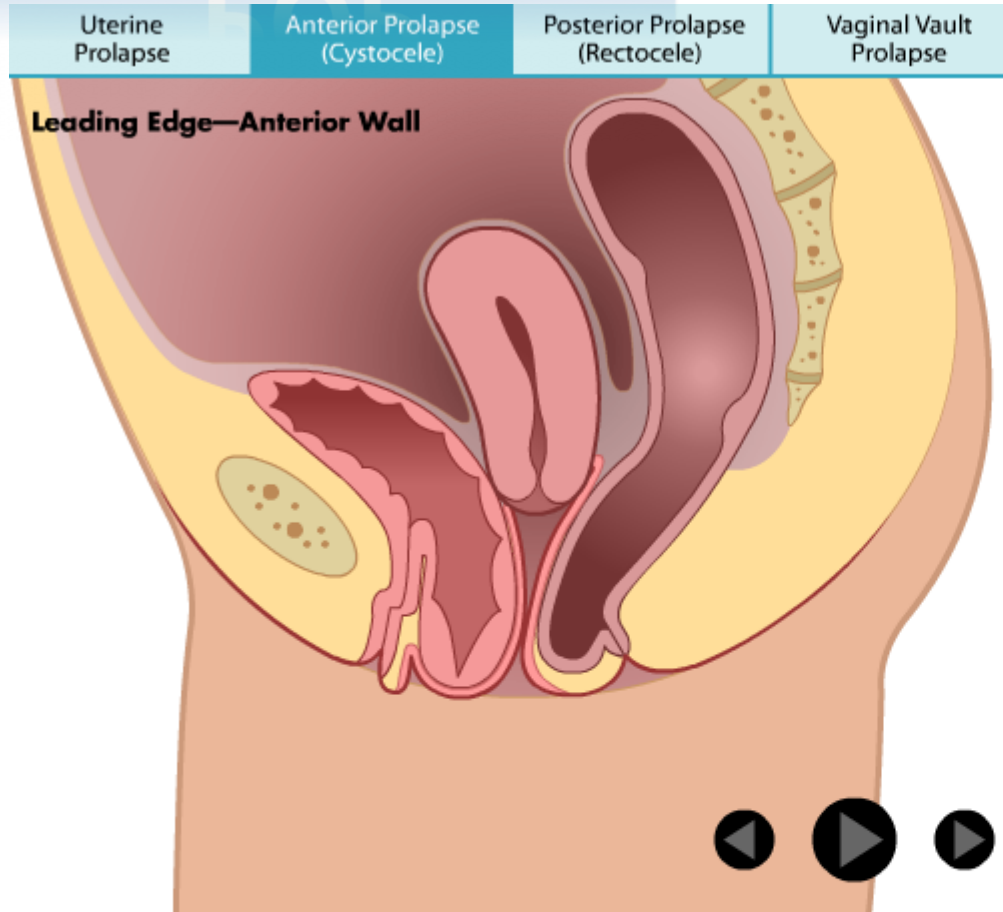

SINTOMI

LUTS
Incontinenza da Sforzo
Ingombro vag.
Dispareunia

visione laterale

POP

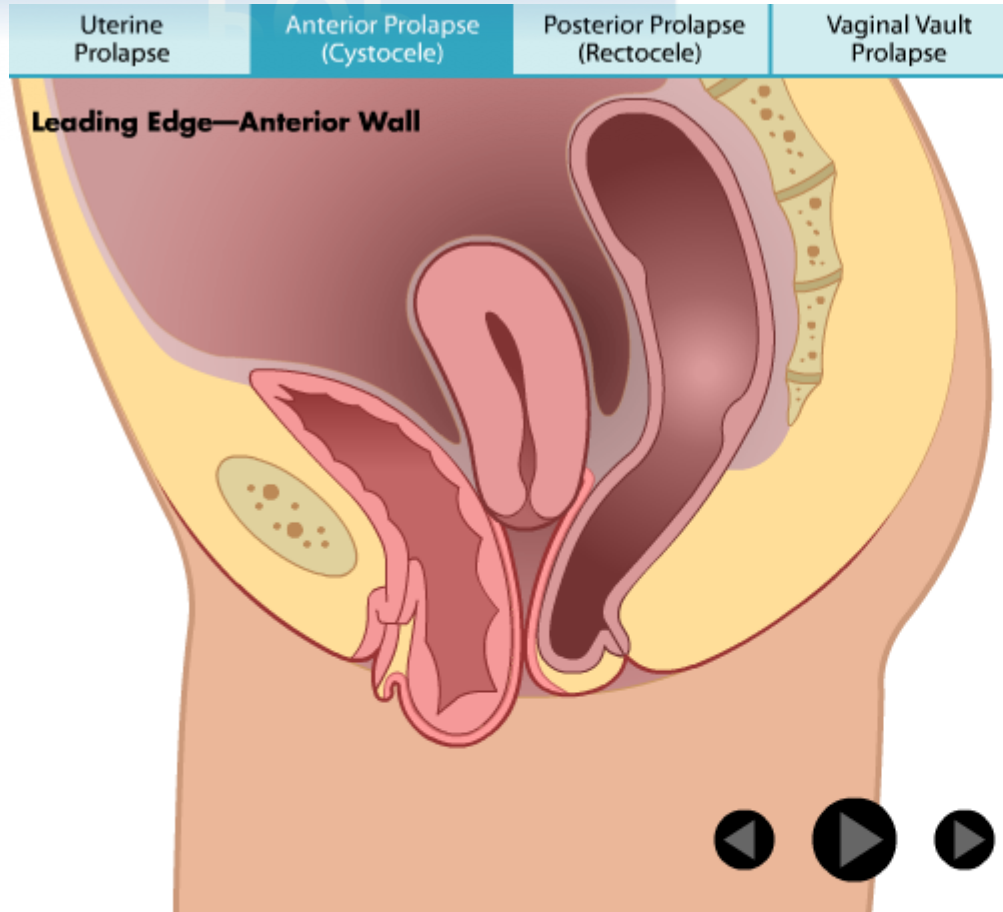

SINTOMI

LUTS
Incontinenza da Sforzo
Ingombro vag.
Dispareunia

visione laterale

POP

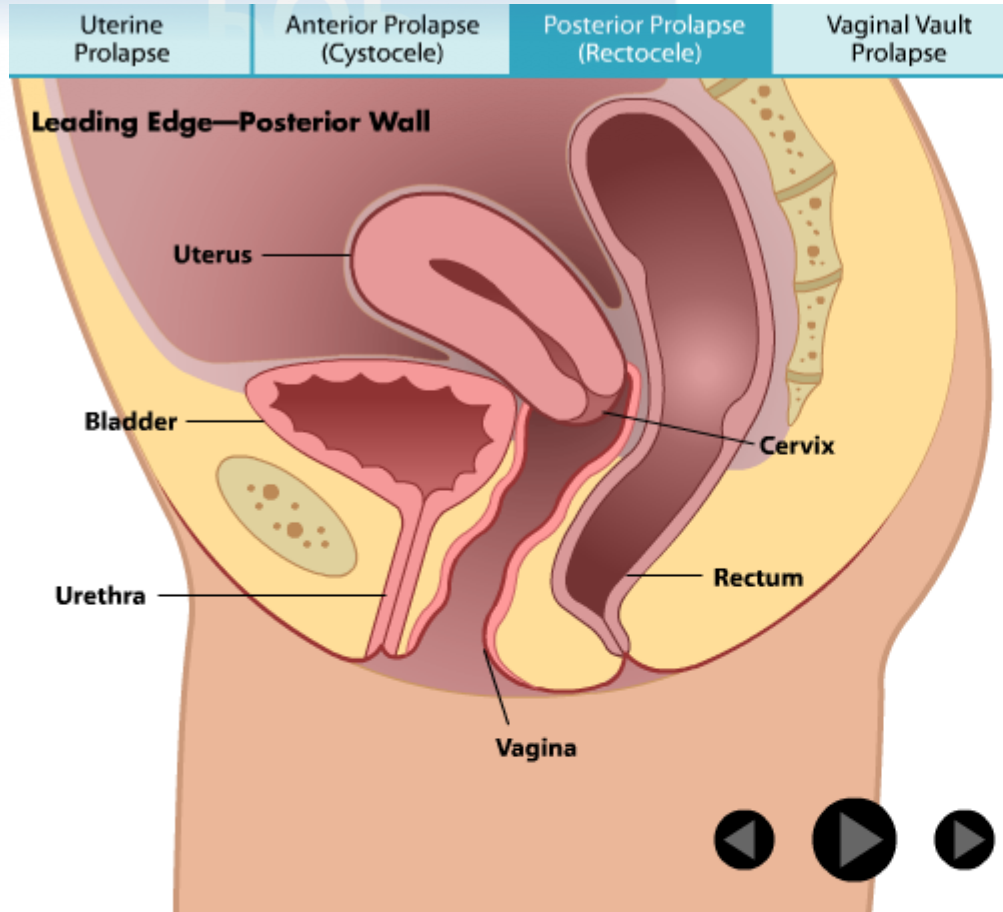

SINTOMI

LUTS
Incontinenza da Sforzo
Ingombro vag.
Dispareunia

visione laterale

POP

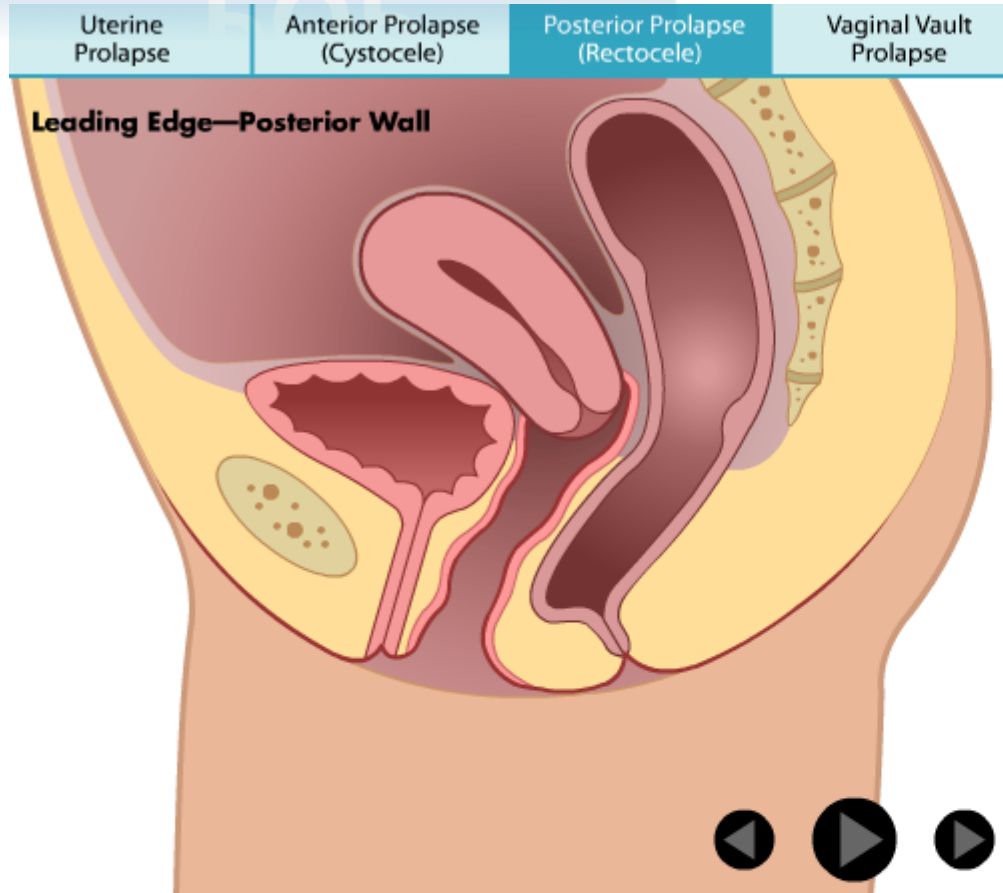

SINTOMI

LUTS
Incontinenza da Sforzo
Ingombro vag.
Dispareunia

visione laterale

POP



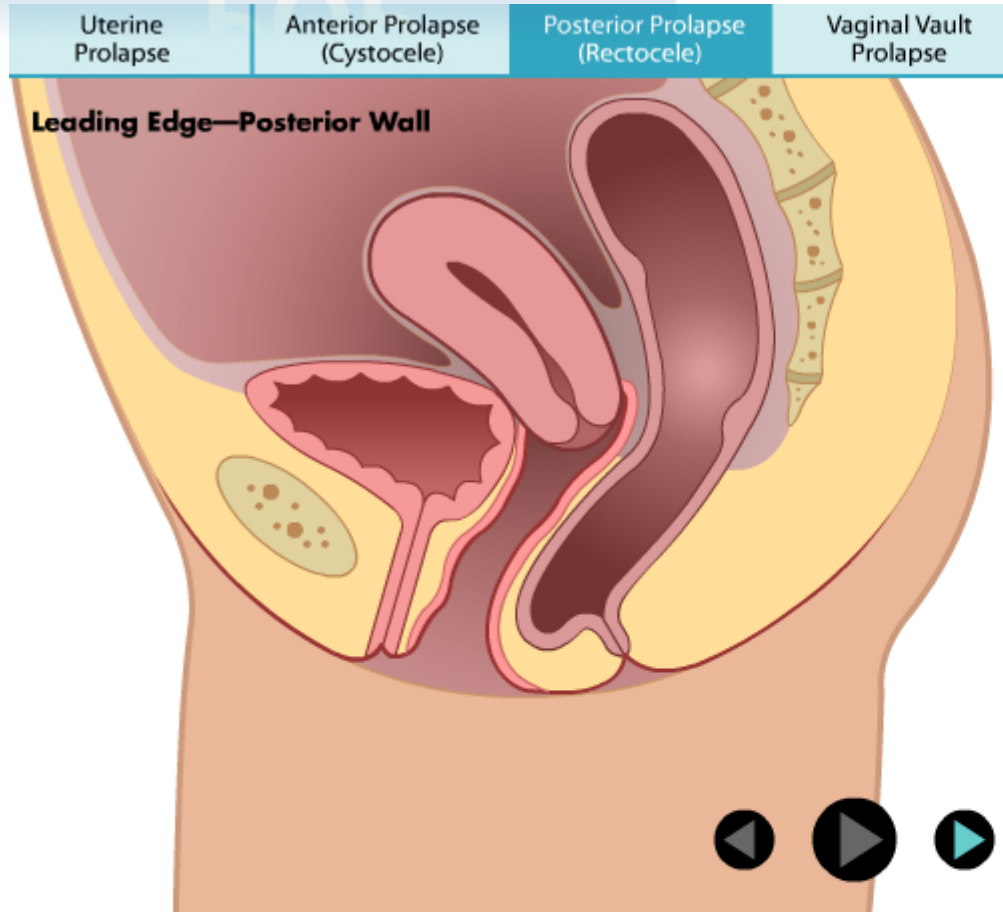

SINTOMI

LUTS

Incontinenza da
Sforzo
Ingombro vag.
Dispareunia

visione laterale

POP



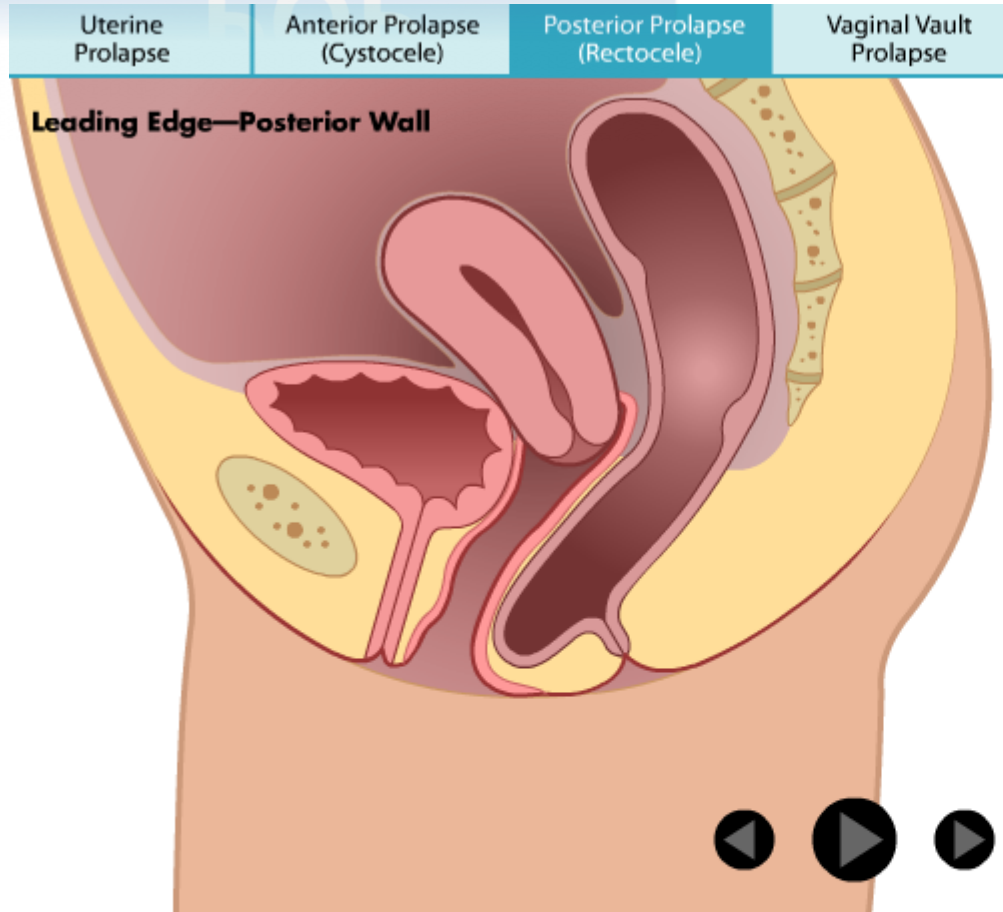

SINTOMI

LUTS

Incontinenza da
Sforzo
Ingombro vag.
Dispareunia

visione laterale

POP



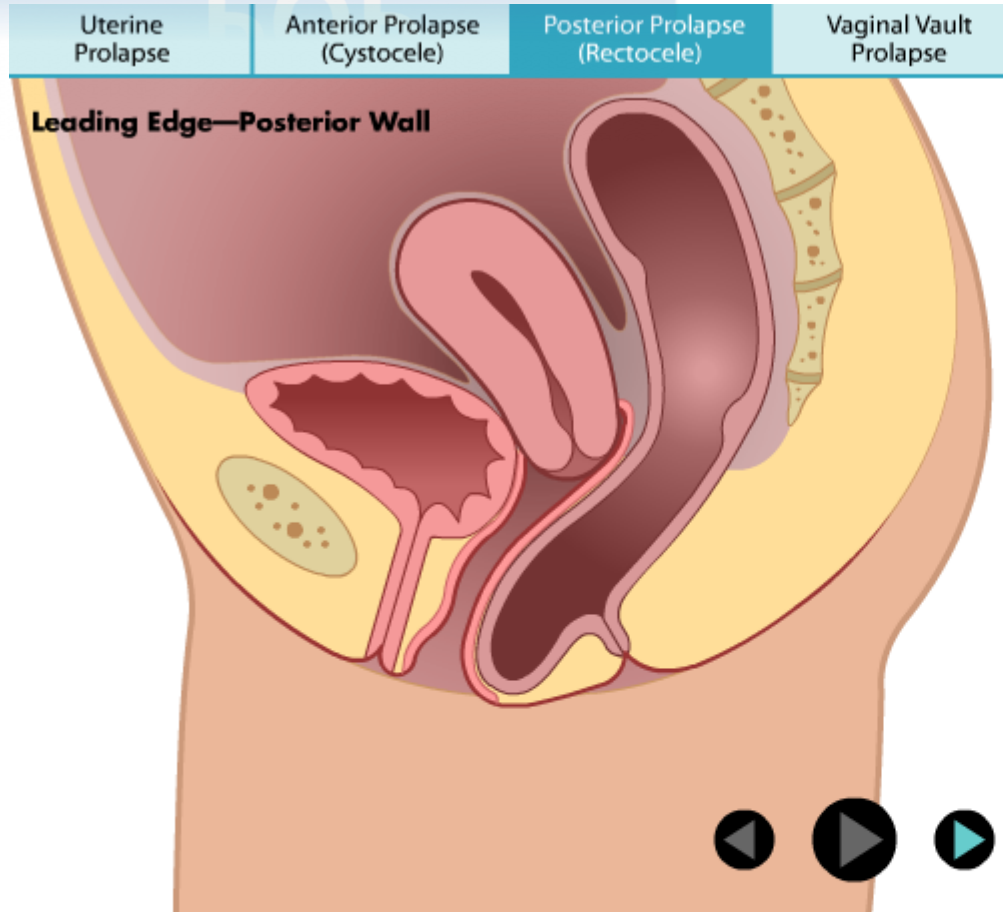

SINTOMI

LUTS

Incontinenza da
Sforzo
Ingombro vag.
Dispareunia

visione laterale

POP



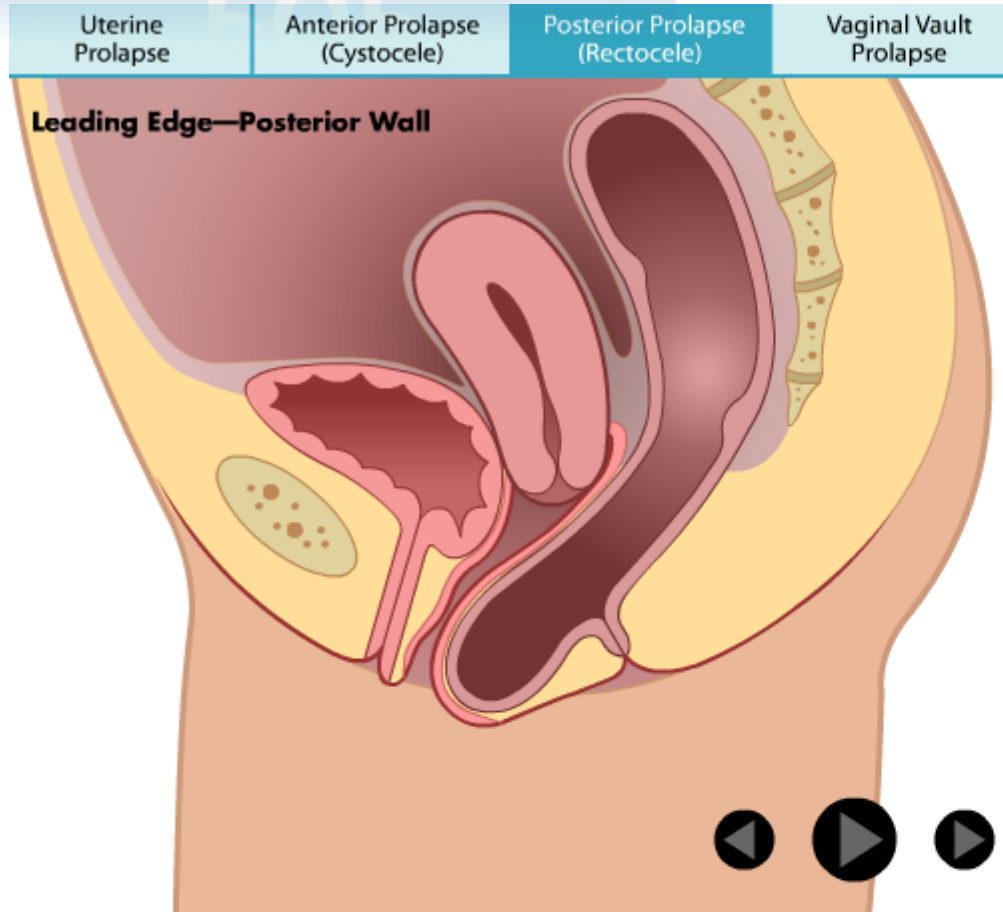

SINTOMI

LUTS

Incontinenza da
Sforzo
Ingombro vag.
Dispareunia

visione laterale

POP



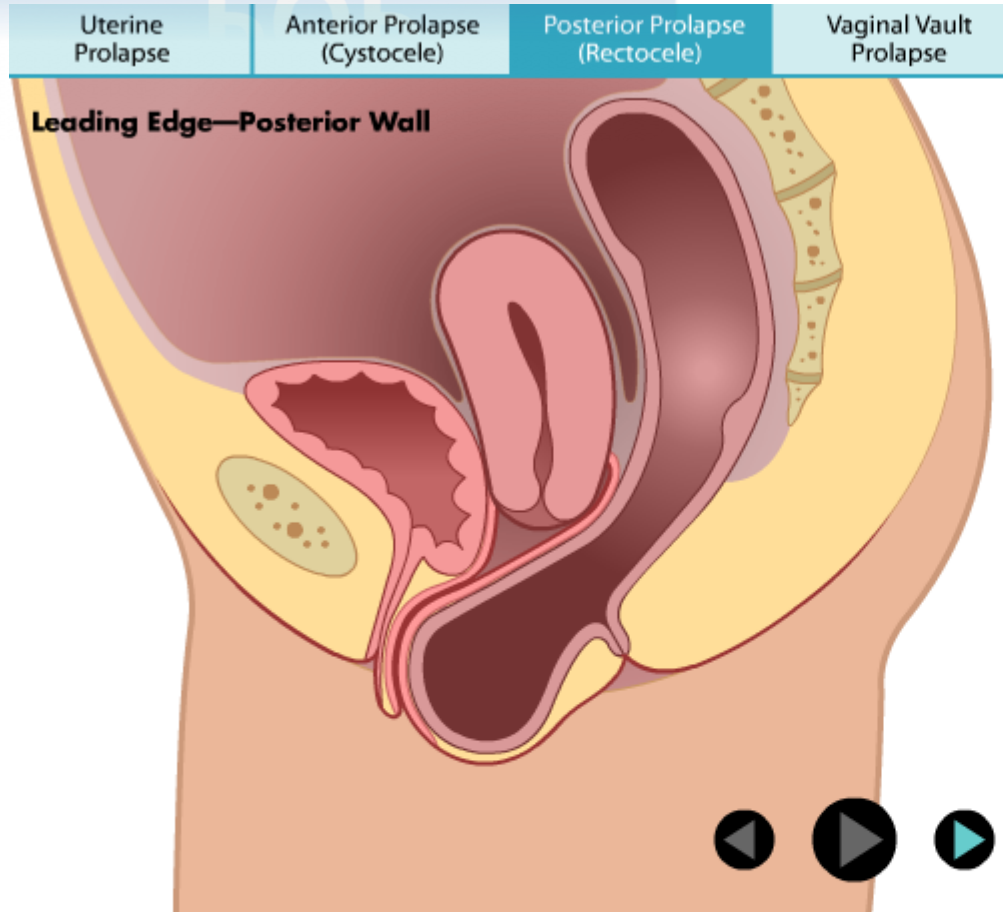

SINTOMI

LUTS

Incontinenza da
Sforzo
Ingombro vag.
Dispareunia

visione laterale

POP

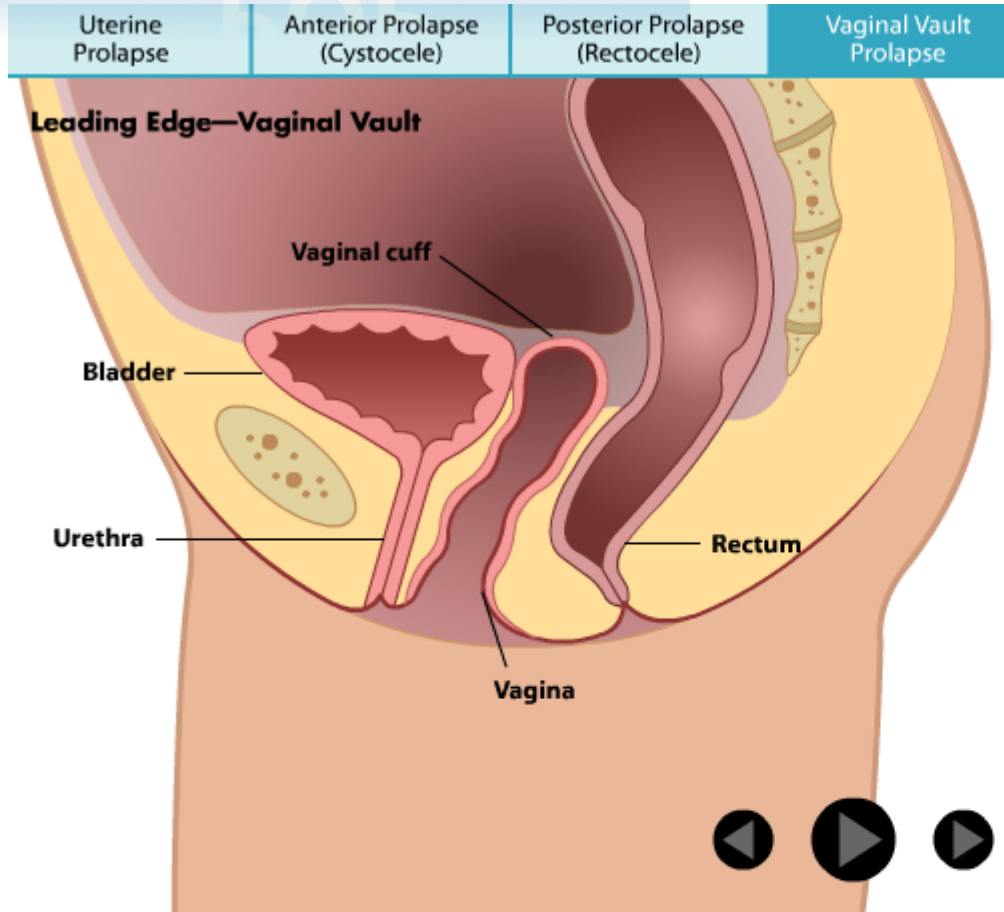

SINTOMI

LUTS
Incontinenza da Sforzo
Ingombro vag.
Dispareunia

visione laterale

POP

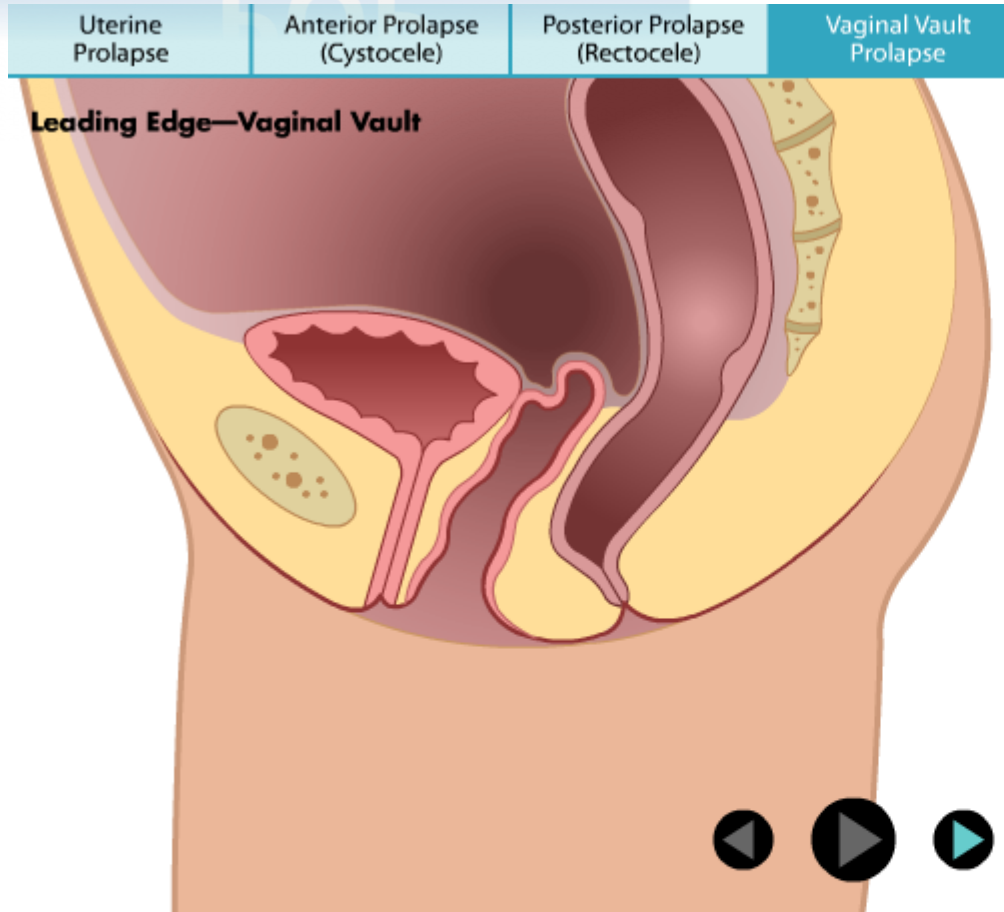

SINTOMI

LUTS
Incontinenza da
Sforzo
Ingombro vag.
Dispareunia

visione laterale

POP

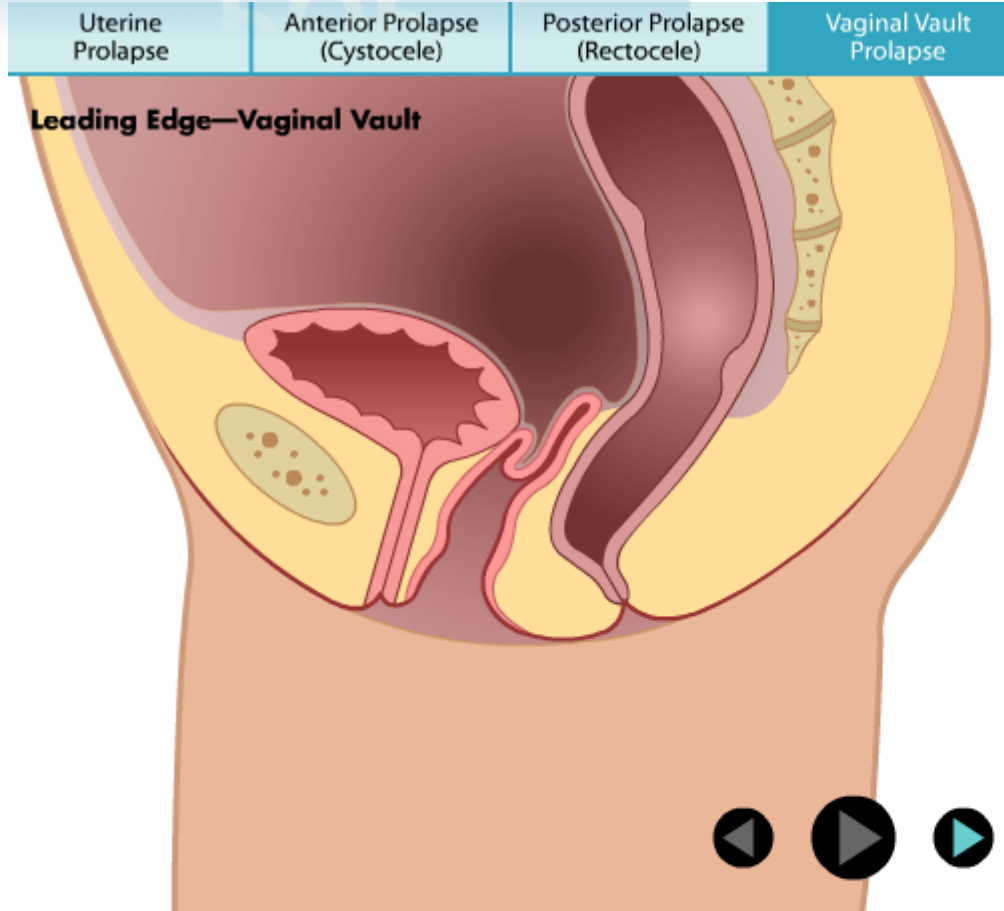

SINTOMI

LUTS
Incontinenza da Sforzo
Ingombro vag.
Dispareunia

visione laterale

POP



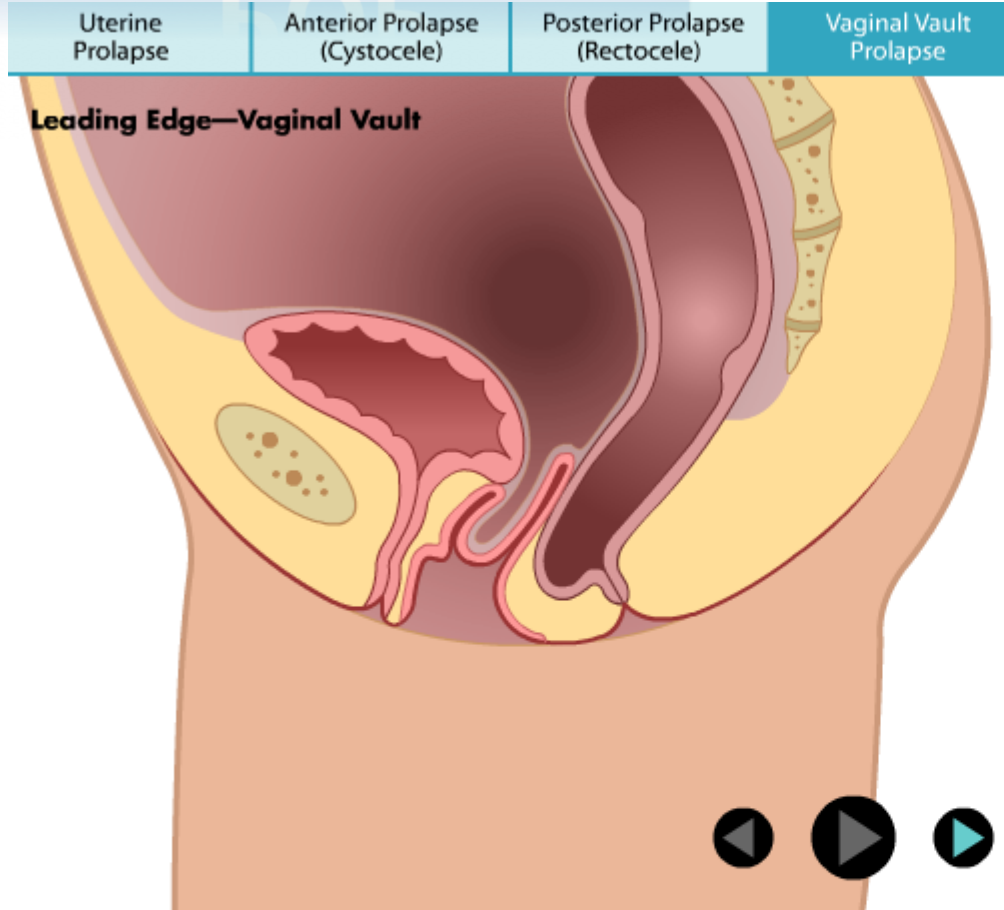

SINTOMI

LUTS

Incontinenza da
Sforzo
Ingombro vag.
Dispareunia

visione laterale

POP

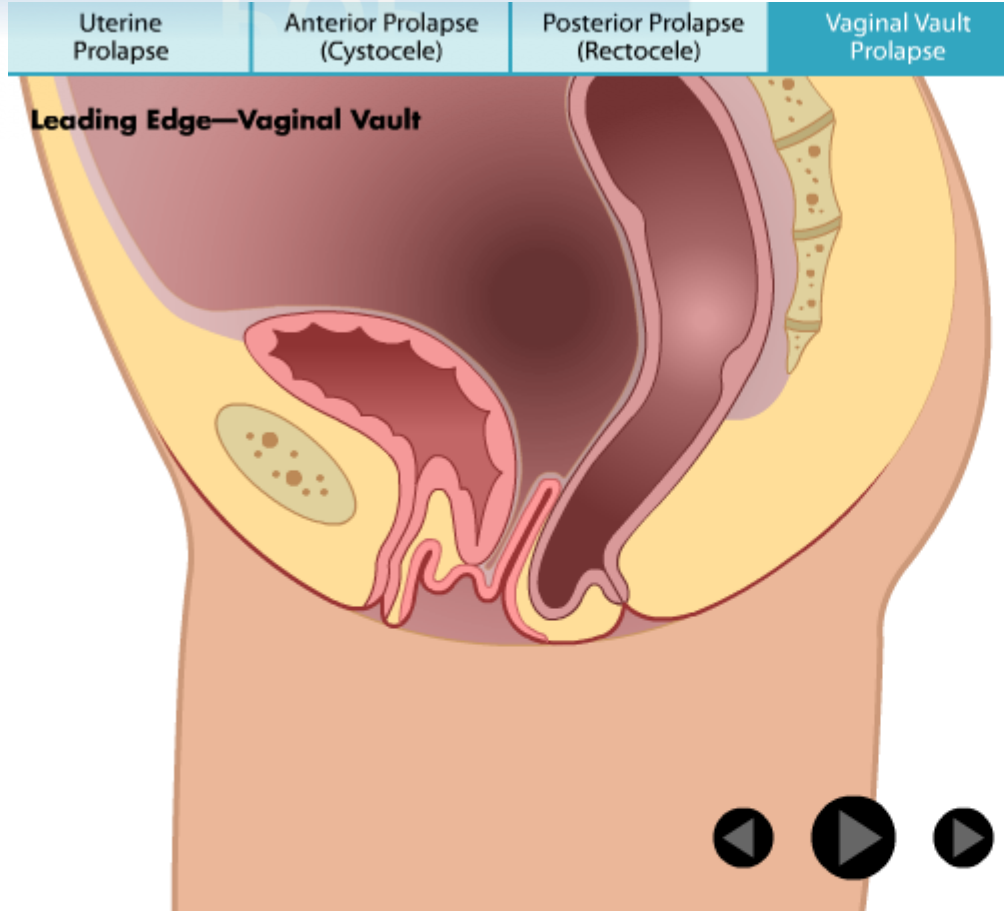

SINTOMI

LUTS
Incontinenza da Sforzo
Ingombro vag.
Dispareunia

visione laterale

POP



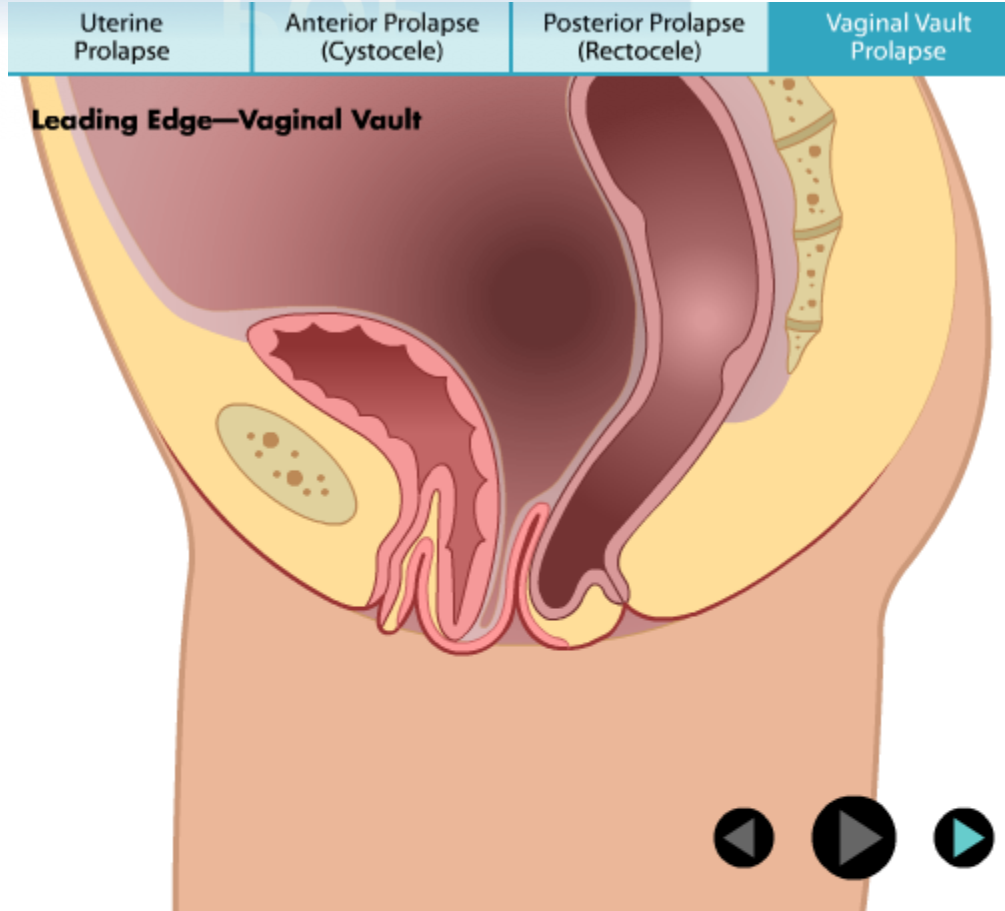

SINTOMI

LUTS

Incontinenza da
Sforzo
Ingombro vag.
Dispareunia

visione laterale

POP

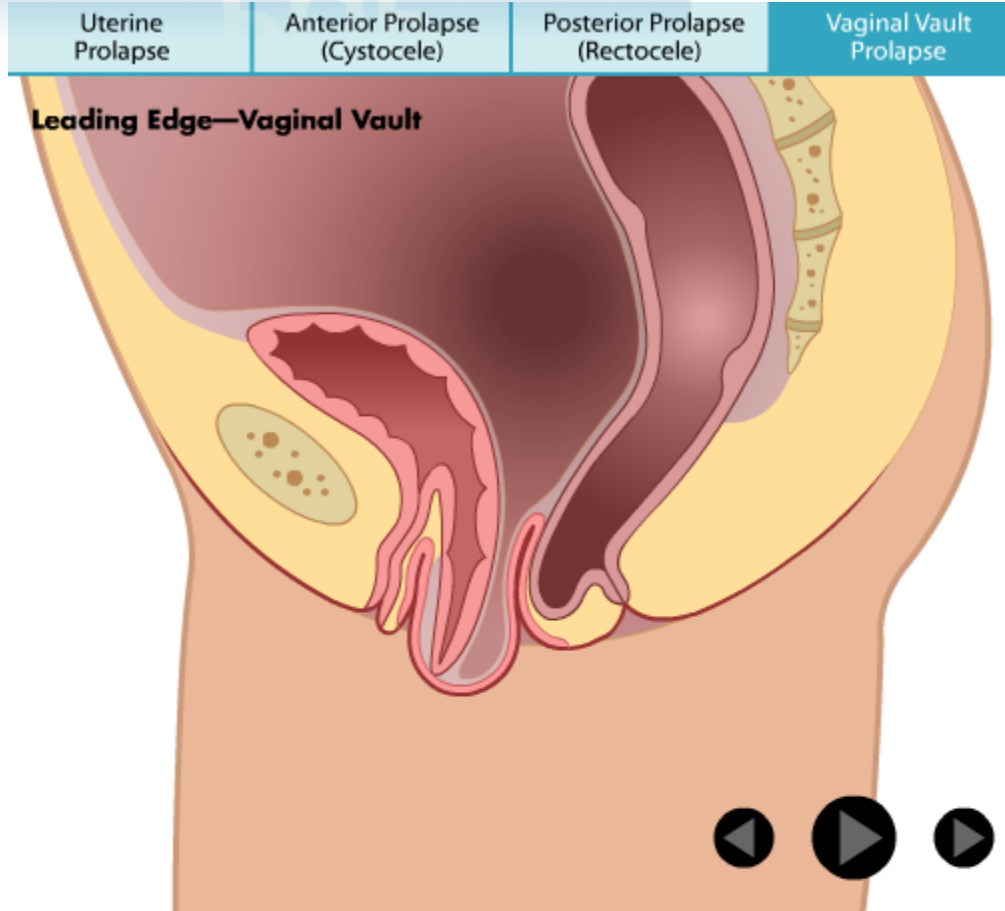

SINTOMI

LUTS
Incontinenza da Sforzo
Ingombro vag.
Dispareunia

visione laterale

POP

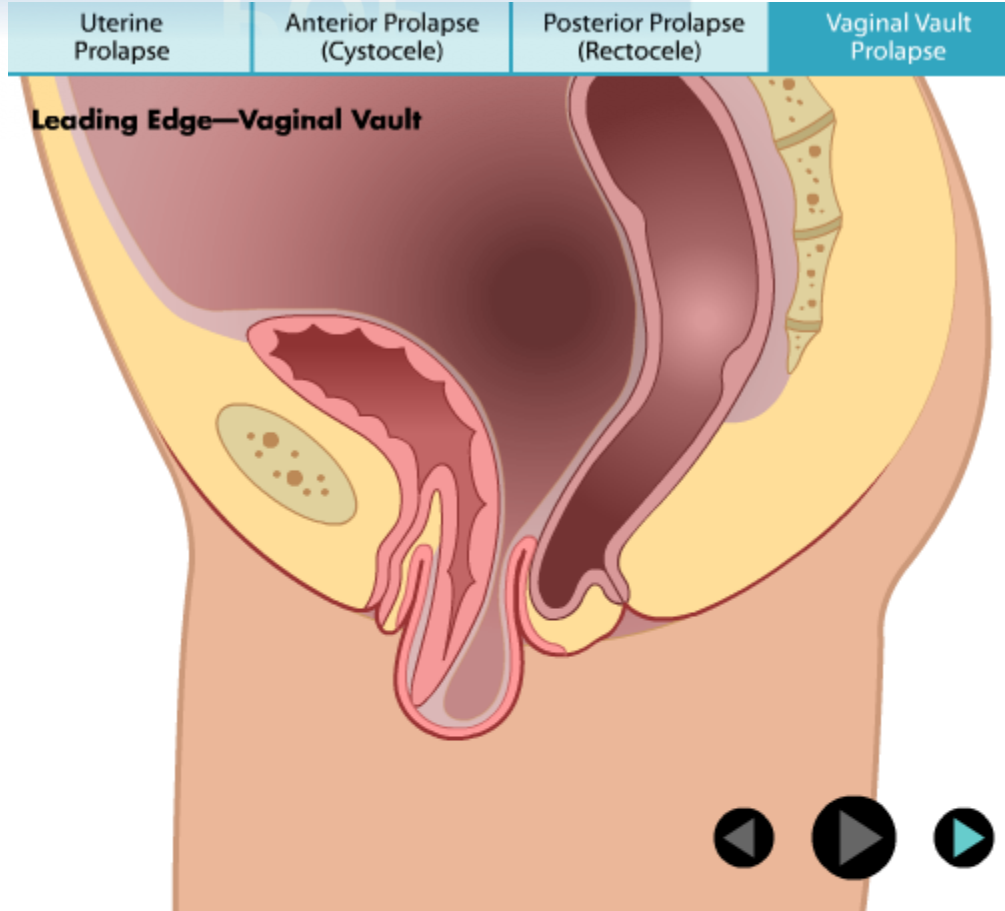

SINTOMI

LUTS
Incontinenza da
Sforzo
Ingombro vag.
Dispareunia

visione laterale

POP



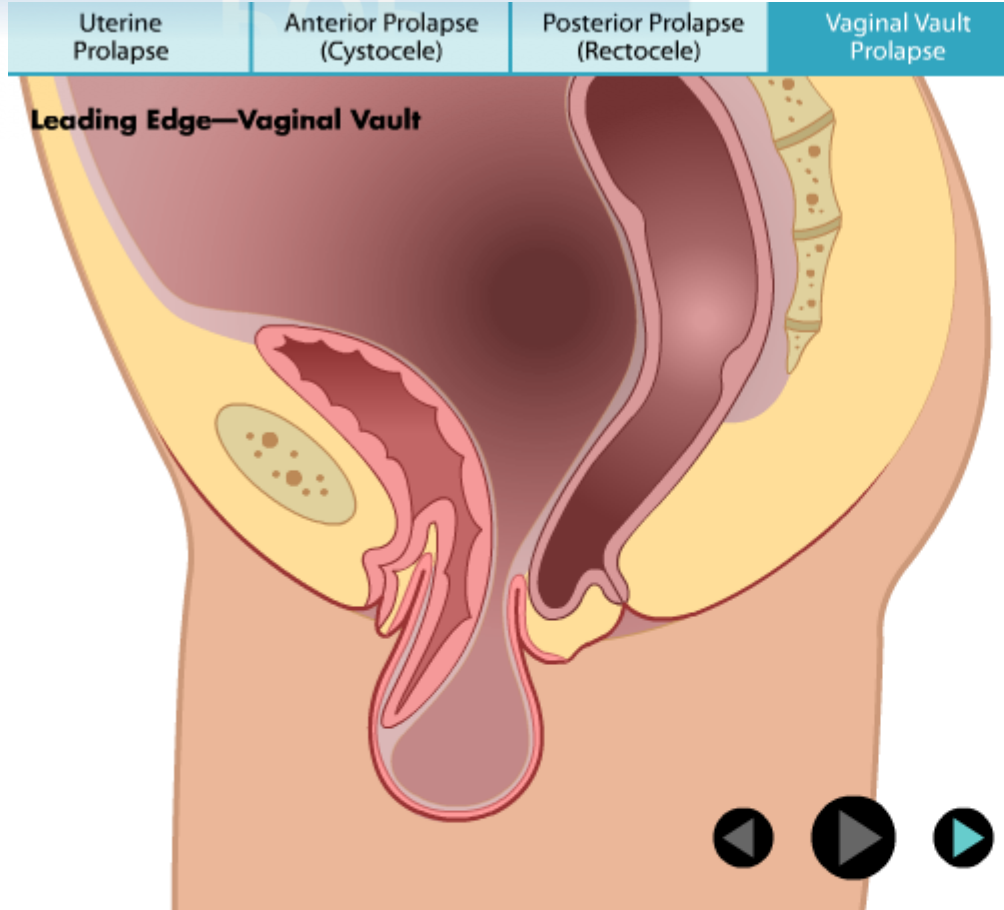

SINTOMI

LUTS

Incontinenza da
Sforzo
Ingombro vag.
Dispareunia

visione laterale

POP



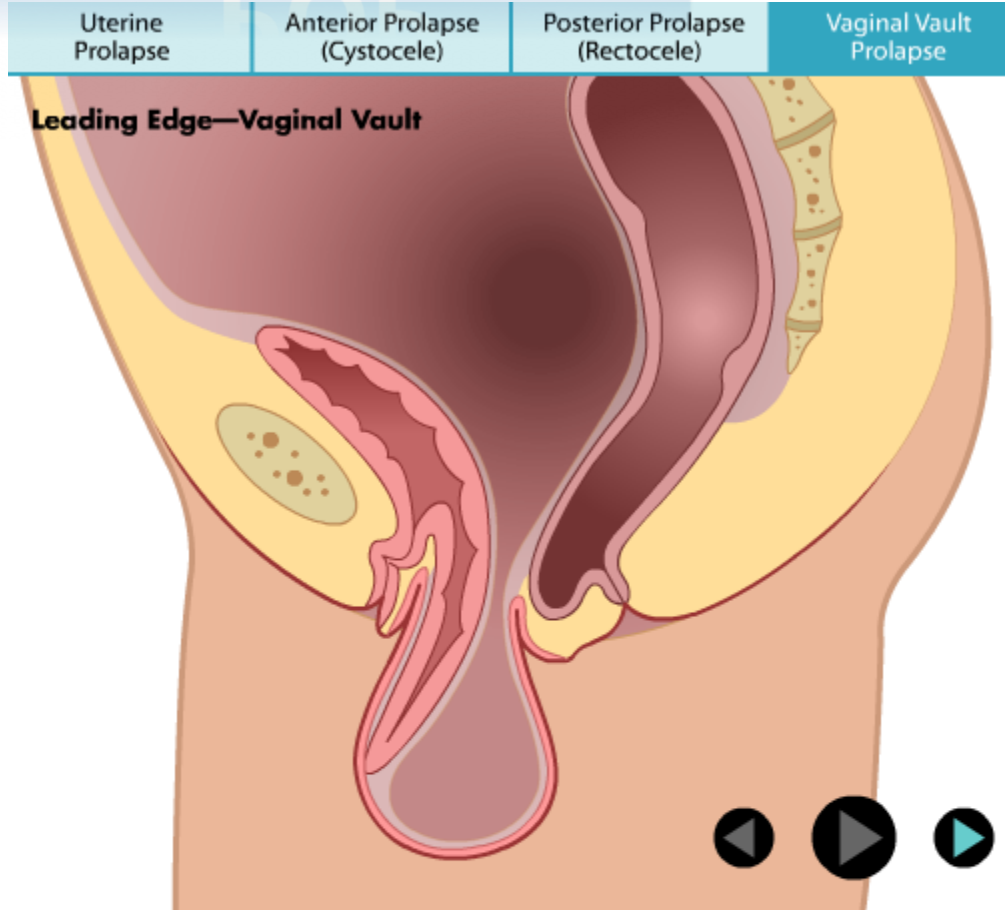

SINTOMI

LUTS

Incontinenza da
Sforzo
Ingombro vag.
Dispareunia

POP

TERAPIA

SINTOMI

LUTS
Incontinenza da
Sforzo
Ingombro vag.
Dispareunia

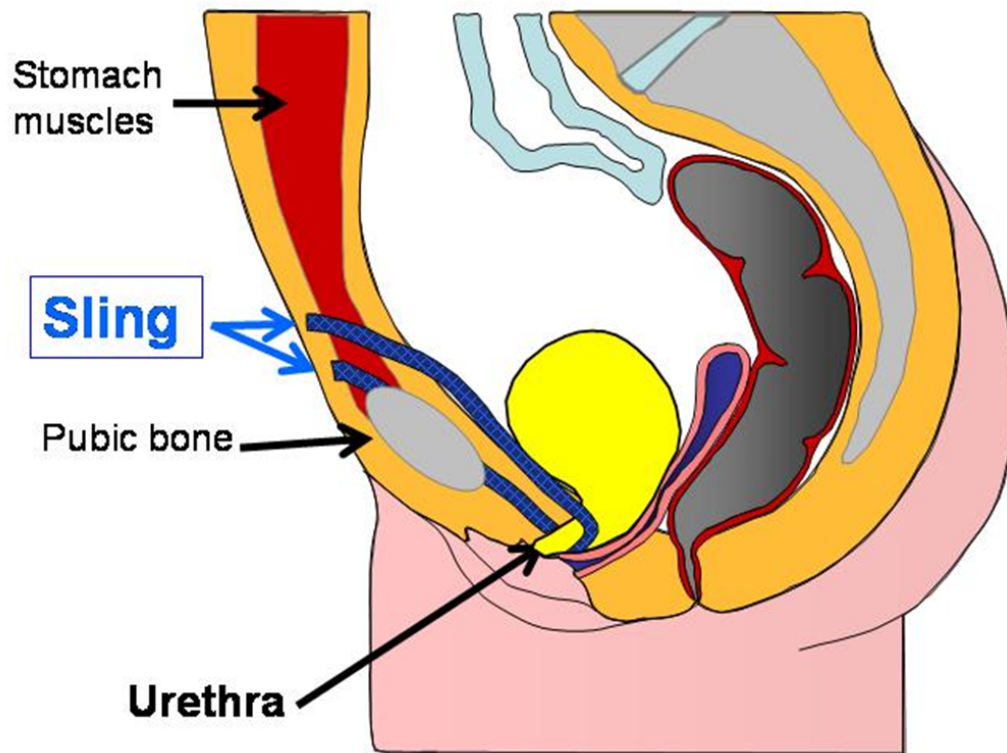

POP

TERAPIA

SINTOMI

LUTS
Incontinenza da
Sforzo
Ingombro vag.
Dispareunia



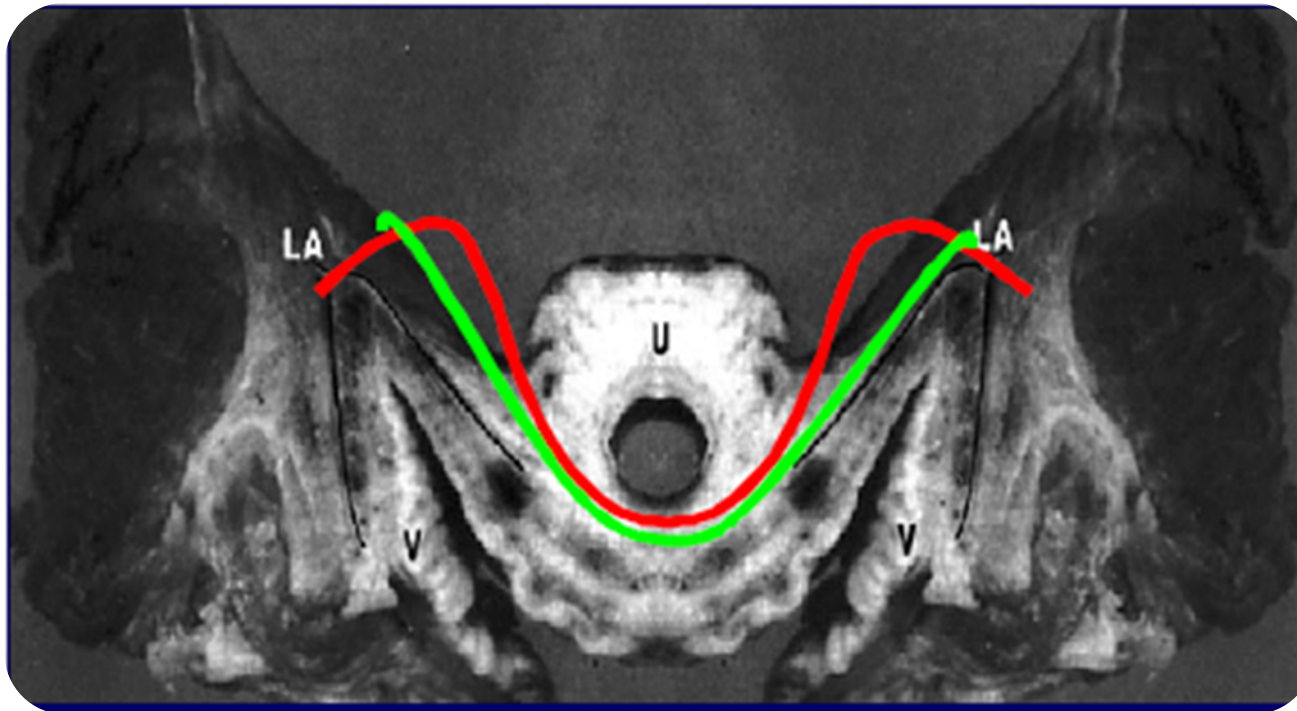

POP

TERAPIA



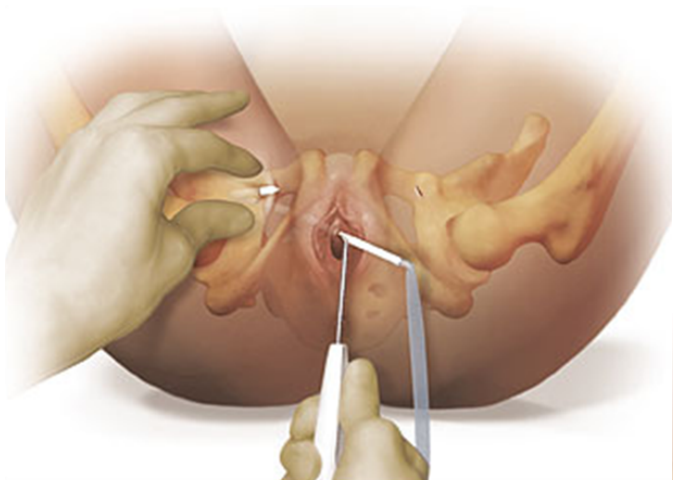

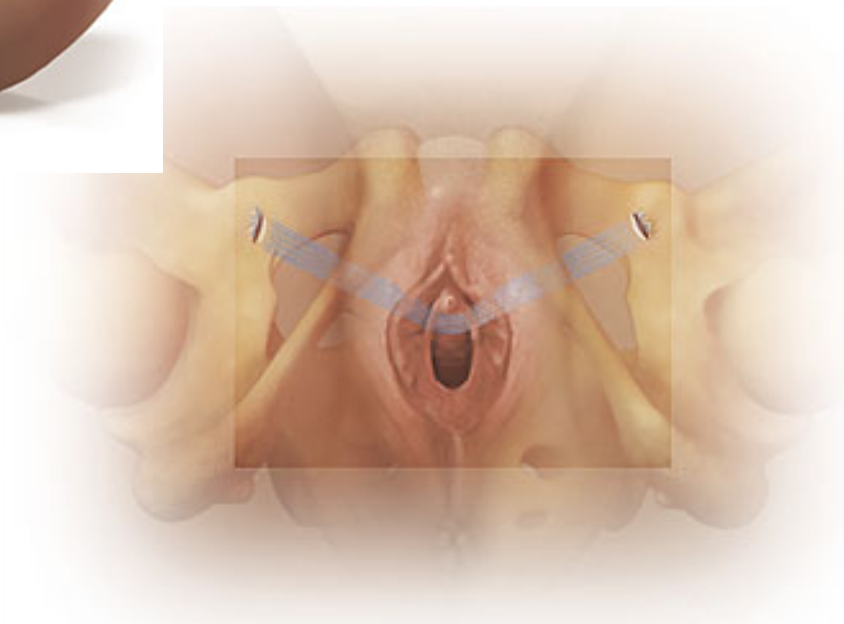

SINTOMI

LUTS

**Incontinenza da
Sforzo**

Ingombro vag.

Dispareunia

POP

TERAPIA



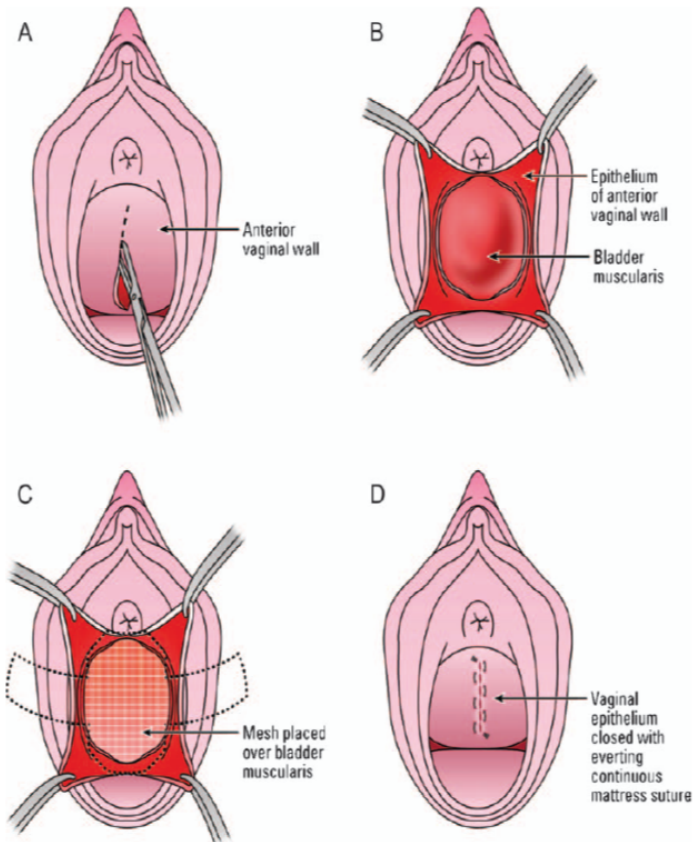

SINTOMI

LUTS
Incontinenza da Sforzo
Ingombro vag.
Dispareunia



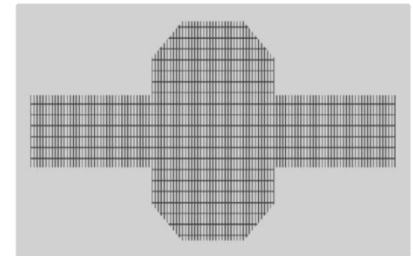

POP

TERAPIA

SINTOMI

LUTS

Incontinenza da
Sforzo

Ingombro vag.
Dispareunia



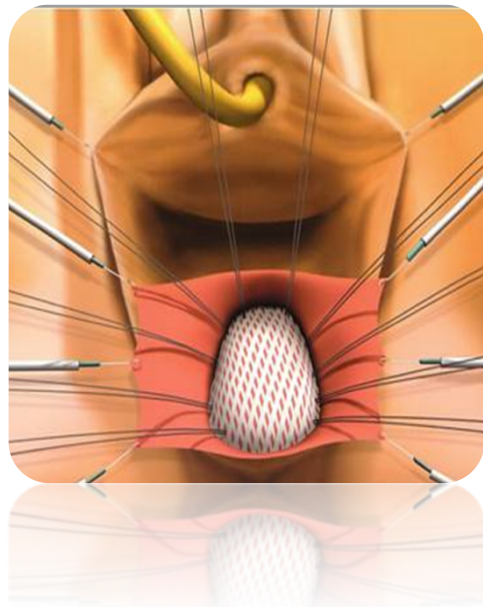

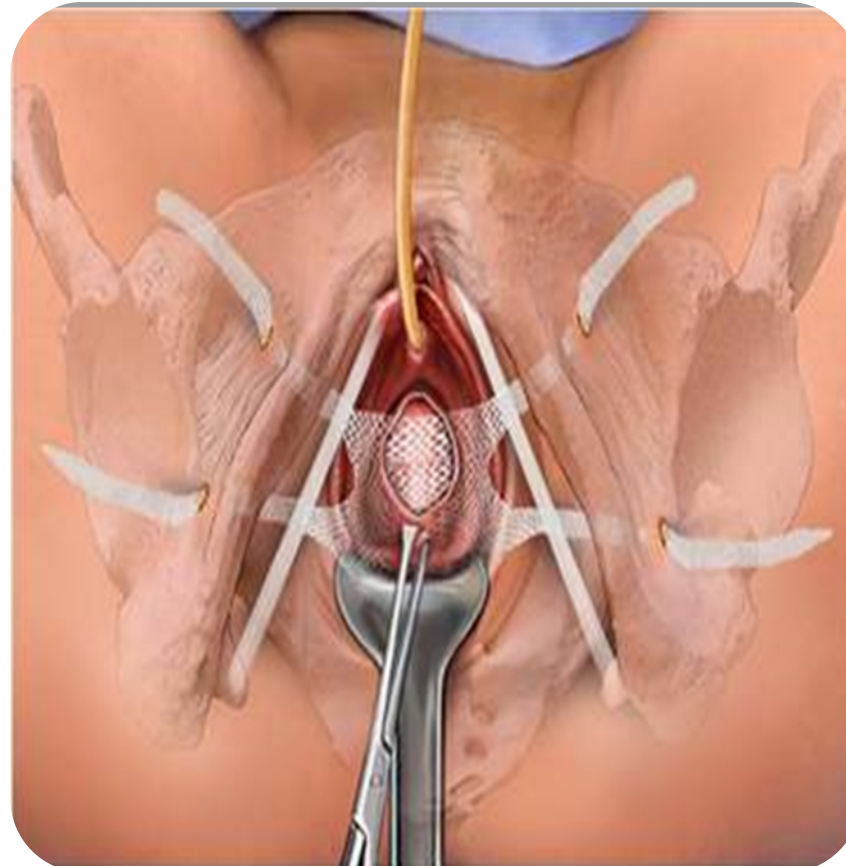

POP

TERAPIA

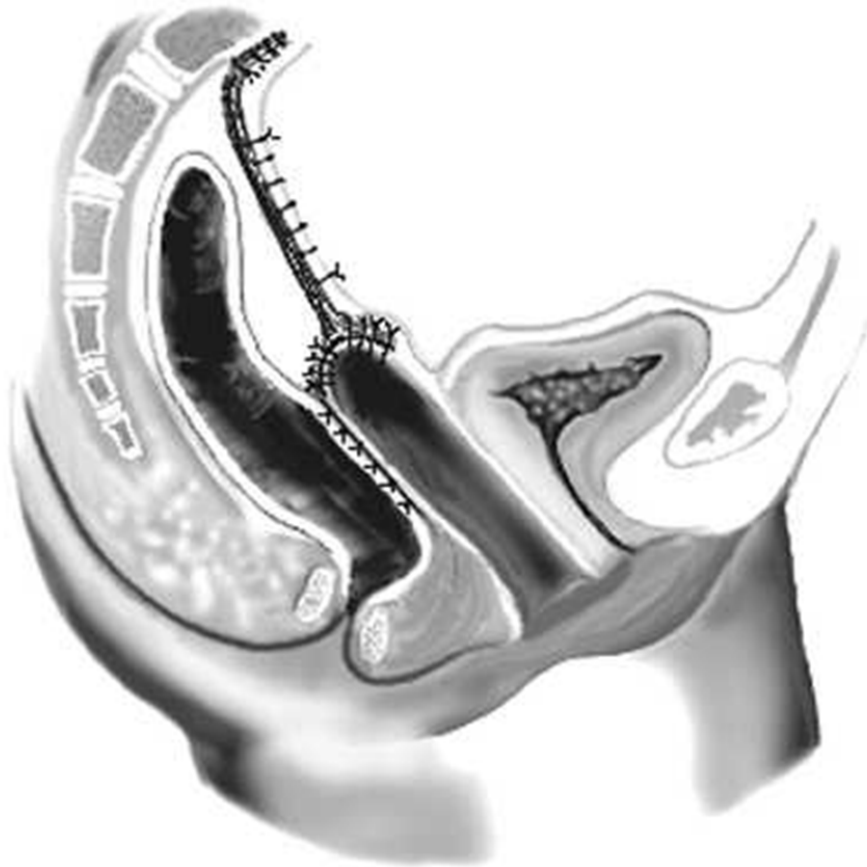

SINTOMI

LUTS
Incontinenza da
Sforzo
Ingombro vag.
Dispareunia

POP

TERAPIA



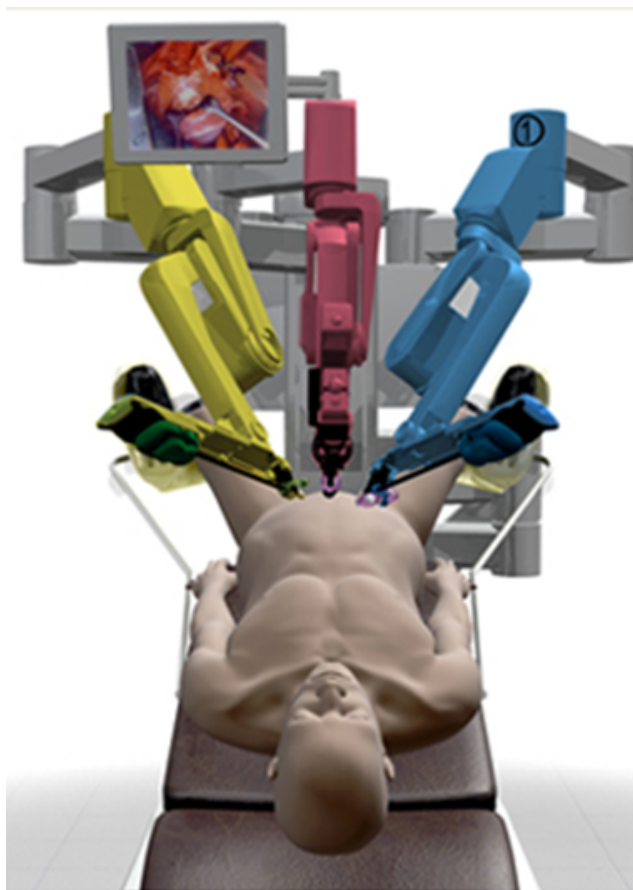

SINTOMI

LUTS
Incontinenza da
Sforzo
Ingombro vag.
Dispareunia



ISTERECTOMIA?

TERAPIA



SINTOMI

LUTS

Incontinenza da
Sforzo
Ingombro vag.
Dispareunia



Ham. To be, or not to be, I there's the point,

POP

TERAPIA



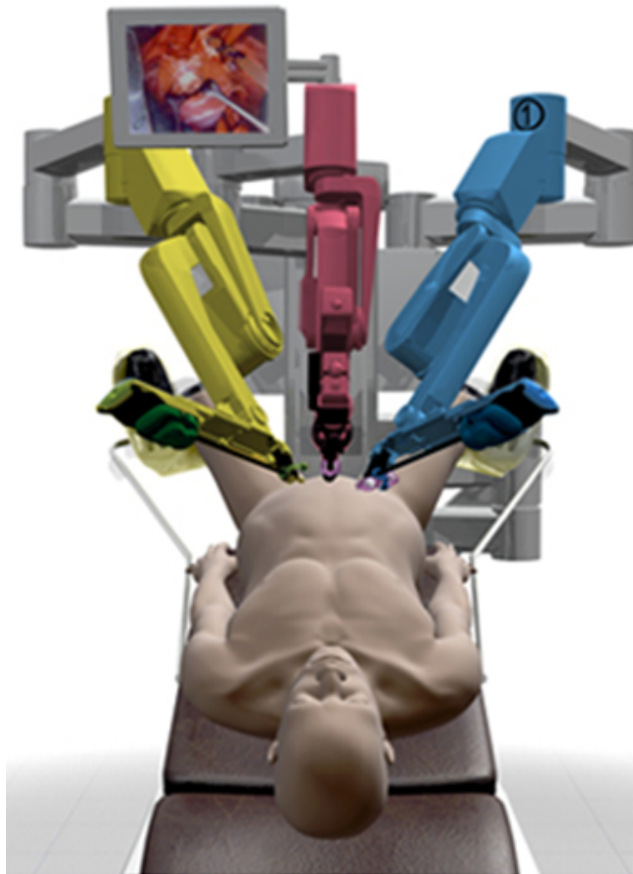

SINTOMI

LUTS
Incontinenza da
Sforzo
Ingombro vag.
Dispareunia





REGIONE VENETO
AZIENDA OSPEDALIERA DI PADOVA
UNIVERSITA' DEGLI STUDI DI PADOVA
DIPARTIMENTO DI SCIENZE CHIRURGICHE,
ONCOLOGICHE E GASTROENTEROLOGICHE
CLINICA UROLOGICA



www.fabriziodalmoro.com/studenti.html

Grazie!